# Renal cortical necrosis: A life-threatening manifestation of primary antiphospholipid antibody syndrome

Sir

The kidney is a major target organ in antiphospholipid antibody syndrome (APLAS).<sup>[1]</sup> A 28-year-old female patient with a history of three first trimester abortions presented with decreased urine output for 2 weeks following an episode of fever. She was hypertensive for the past 4 years and was on irregular treatment. On admission, her serum creatinine was 7.4 mg/dl, urine examination showed 3+ albuminuria and active urinary sediments, and ultrasonography revealed normal sized kidneys. Antinuclear antibody and anti-dsDNA were negative, C3, C4 levels were normal. Lupus anticoagulant and anticardiolipin anticoagulants were positive. The patient was dialyzed, and renal biopsy was performed which

Indian Journal of Nephrology May 2016 / Vol 26 / Issue 3 233

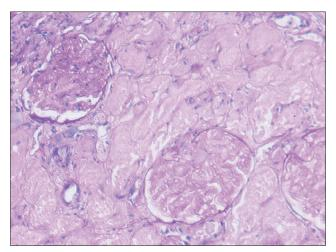

Figure 1: Figure showing patchy cortical necrosis with ghost glomeruli

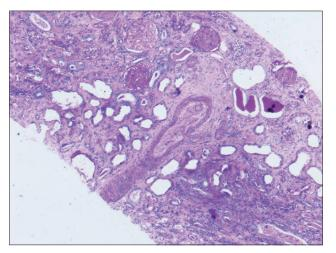

Figure 2: Mucoid intimal hyperplasia of medium sized artery

revealed the evidence of patchy cortical necrosis in the cortex showing ghost glomeruli and tubules [Figure 1]. Small and medium-sized blood vessels showed mucoid intimal hyperplasia with arteriosclerosis causing marked luminal narrowing [Figure 2]. Immunofluorescence was negative for IgG, IgM, IgA, and C3 with overall features suggestive of patchy cortical necrosis with features of malignant hypertension. In view of the possibility of primary APLAS, she was stared on aspirin, prednisolone, and antihypertensives. Her urine output gradually improved to about 1.5-2 L/day. The serum creatinine, however persistent at around 4-5 mg/dl. Her lupus anticoagulant and anticardiolipin antibody levels remained high even after 12 weeks confirming the diagnosis of primary APLAS.

Cortical necrosis continues to be encountered in our part of the world.[2] Renal cortical necrosis accounts for

2% cases of acute kidney injury (AKI) in Western world while it accounts for 7-9% cases of AKI in developing countries.[3] Obstetric causes are responsible for more than 50% cases of acute cortical necrosis while other causes include snake bite, hemolytic uremic syndrome, acute pancreatitis, acute gastroenteritis, and septicemia.[2] APLAS is a constellation of diverse clinical manifestations related principally to hypercoagulable state. Renal manifestations pf primary APLAS include renal artery lesions, glomerular capillary thrombosis, thrombotic microangiopathy, renal cortical necrosis, renal vein thrombosis, and APSN.[1] Cortical necrosis seems to be due to occlusion of small parenchymal blood vessels. These are generally asymptomatic, however, if they are multiple or generalized they may lead to patchy or diffuse cortical necrosis. [4] Another presentation of renal cortical ischemia is slowly progressive ischemia causing renal failure in long-term. Clinically, the patient will have hypertension, proteinuria, and progressive renal failure. [5] Regarding treatment, class of therapeutic drugs, intensity, and duration of treatment remain controversial. Prednisolone, aspirin, heparin, low-molecular-weight heparin, and plasmapheresis have been used in the treatment with variable results.

## Financial support and sponsorship Nil.

## **Conflicts of interest**

There are no conflicts of interest.

## N. Raveendran, K. S. Godara, R. S. Tanwar, P. Beniwal, V. Malhotra

Department of Nephrology, SMS Medical College, Jaipur, Rajasthan, India

#### Address for correspondence:

Dr. N. Raveendran, Department of Nephrology, SMS Medical College, Jaipur - 302 004, Rajasthan, India. E-mail: nishadravi@gmail.com

#### References

- Nzerue CM, Hewan-Lowe K, Pierangeli S, Harris EN. "Black swan in the kidney": Renal involvement in the antiphospholipid antibody syndrome. Kidney Int 2002;62:733-44.
- Chugh KS, Jha V, Sakhuja V, Joshi K. Acute renal cortical necrosis - A study of 113 patients. Ren Fail 1994;16:37-47.
- Prakash J, Vohra R, Wani IA, Murthy AS, Srivastva PK, Tripathi K, et al. Decreasing incidence of renal cortical necrosis in patients with acute renal failure in developing countries: A single-centre experience of 22 years from Eastern India. Nephrol Dial Transplant 2007;22:1213-7.

- Asherson RA. The catastrophic antiphospholipid syndrome. J Rheumatol 1992;19:508-12.
- Leaker B, McGregor A, Griffiths M, Snaith M, Neild GH, Isenberg D. Insidious loss of renal function in patients with anticardiolipin antibodies and absence of overt nephritis. Br J Rheumatol 1991;30:422-5.

This is an open access article distributed under the terms of the Creative Commons Attribution-NonCommercial-ShareAlike 3.0 License, which allows others to remix, tweak, and build upon the work non-commercially, as long as the author is credited and the new creations are licensed under the identical terms.

Access this article online	
Quick Response Code:	Mohoito
	Website: www.indianjnephrol.org  DOI: 10.4103/0971-4065.171229

How to cite this article: Raveendran N, Godara KS, Tanwar RS, Beniwal P, Malhotra V. Renal cortical necrosis: A life-threatening manifestation of primary antiphospholipid antibody syndrome. Indian J Nephrol 2016;26:233-5.