Circulating Monoclonal IgG1-kappa Antibodies Causing Anti-glomerular Basement Membrane Nephritis

Abstract

Anti-glomerular basement membrane (GBM) antibody disease is a rare but well-characterized cause of glomerulonephritis. Patients present with rapidly progressive renal failure with hemoptysis. Early diagnosis is crucial in salvaging the renal damage and life-threatening pulmonary hemorrhage. Plasmapheresis and immunosuppression is the mode of therapy. Anti-GBM antibodies are polyclonal in nature. However, rare monoclonal antibodies can cause similar destruction of glomerular capillary walls. We describe distinct combination of circulating monoclonal and anti-GBM nephritis.

Keywords: Anti-GBM crescentic glomerulonephritis, plasma cell dyscrasia, rapidly progressive glomerulonephritis

Introduction

Anti-glomerular basement membrane (GBM) glomerulonephritis is а rare autoimmune disease manifesting rapidly progressive as glomerulonephritis (RPGN) and pulmonary hemorrhage.[1] These are nearly always polyclonal IgG with exceptional cases of polyclonal IgA.^[1] Unlike other autoimmune diseases that have waxing and waning disease course. untreated anti-GBM nephritis progresses rapidly to end-stage kidney disease in almost all cases.^[1] Timely diagnosis and treatment with plasmapheresis and immunosuppressant medications is of paramount importance to salvage the kidney.

Plasma cell dyscrasia (PCD) induced renal damage due to monoclonal immunoglobulins (heavy/light chains) manifests variedly as unexplained anemia/ renal failure and nephrotic illness and reflects histologically either in the form of cast nephropathy, monoclonal immunoglobulin deposit disease (MIDD), or Amyloid light chain/ Amyloid heavy chain-amyloidosis.^[2-4]

Herein, we present a case having combination of anti-GBM glomerulonephritis and paraproteinemia in the form of circulating monoclonal IgG1-kappa antibodies.

Case Report

A 28-year-old male (weight 70.6 kg) presented with edema, gross painless hematuria, and uremic symptoms since 2 weeks. He was nondiabetic, normotensive, and nonalcoholic. Habit of smoking 2-3 cigarettes/day was there since 2 years. On examination, there was bilateral pitting edema, pallor, and normal blood pressure (130/80 mmHg). Urinalysis showed 3+ protein, plenty of red blood cells (RBCs), and RBC casts. Complete blood count revealed hemoglobin, 10.3 g/dl; total leukocyte count, 14,830 cells/mm³; lakhs cells/mm³. and platelets. 2.3 Serum creatinine was 16.5 mg/dl. Serum electrolytes and complements were normal. Total serum calcium was 7.1 mg/dl. Viral markers (hepatitis C virus, hepatitis B surface antigen, human immunodeficiency virus) and antinuclear antineutrophil antibody. cytoplasmic antibody were also negative. Ultrasonogram revealed 12.9 cm kidney size bilaterally with increased echoes. Renal biopsy was performed in view of RPGN.

Renal histology showed four glomeruli, all of which possessed circumferential active cellular crescents and fibrinoid material deposition [Figure 1a]. Capillary tufts were nonproliferative but had disruption of capillary basement membranes and Bowman's capsule. Severe acute tubular

How to cite this article: Vankalakunti M, Nada R, Kumar A, Patro K, Ramakrishnan S, Rangarajan D. Circulating monoclonal IgG1-kappa antibodies causing anti-glomerular basement membrane nephritis. Indian J Nephrol 2017;27:327-9.

- M. Vankalakunti,
- R. Nada¹, A. Kumar¹,
- K. Patro²,
- S. Ramakrishnan²,
- D. Rangarajan²

Department of Nephropathology, Manipal Hospital, ²Department of Nephrology, NU Hospitals, Bengaluru, Karnataka, ¹Department of Histopathology, Postgraduate Institute of Medical Education and Research, Chandigarh, India

Address for correspondence: Dr. M. Vankalakunti, Department of Nephropathology, Manipal Hospital, Rustom Bagh, Bengaluru - 560 017, Karnataka, India. E-mail: vkmahesh123@gmail. com



This is an open access article distributed under the terms of the Creative Commons Attribution-NonCommercial-ShareAlike 3.0 License, which allows others to remix, tweak, and build upon the work non-commercially, as long as the author is credited and the new creations are licensed under the identical terms.

For reprints contact: reprints@medknow.com

injury was noticed. There was no giant cell reaction. Immunofluorescence panel (Dako: IgG, IgA, IgM, C3, C1q, kappa, and lambda) showed strong linear uninterrupted staining with IgG (4+ on a scale of 0–4) and kappa (4+ on a scale of 0–4) along glomerular capillary walls (GCW) in all seven glomeruli [Figure 1b-d]. Rest of the panel was negatively stained. Further subclass of IgG performed showed positive staining with IgG1 (3+ on a scale of 0–4) along GCW and negative for IgG2, IgG3, and IgG4 [Figure 2a-d]. All seven glomeruli in immunofluorescence core possessed circumferential crescents. Ultrastructure of kidney retrieved from paraffin block did not show any powdery or electron-dense deposits in glomeruli and tubular basement membranes.

A diagnosis of anti-GBM crescentic glomerulonephritis with monoclonality (IgG1-kappa light chain restriction) was made. Further detailed post-biopsy serum investigations are shown in Table 1.

The patient was treated with intravenous (IV) methyl prednisolone 500 mg, 1 dose of cyclophosphamide 500 mg, and subsequently switched to oral steroids 1 mg/kg/day. Eight sessions of plasmapheresis were performed in addition to regular hemodialysis. Targeted therapy including bortezomib-based regimen was discussed with patient attendants, but they were hesitant due to financial constraints and the patient was lost to follow-up.

Discussion

Crescentic glomerulonephritis is the morphologic counterpart of RPGN.^[1] Glomerular histology is characterized by active crescents.^[1] IgG staining along capillary walls is pathognomonic of anti-GBM nephritis,

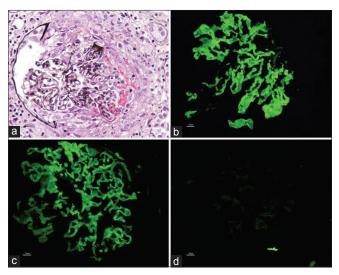

Figure 1: (a) Glomerulus revealing circumferential active cellular crescent with fibrinoid necrosis and disruption of Bowman's capsule (×40, periodic acid-Schiff methenamine silver stain). (b and c) Linear staining along the capillary basement membranes with IgG and kappa light chain, respectively (×40). (d) Negative staining reaction with lambda light chain (×40)

which is often polyclonal. A differential diagnosis of heavy/light deposit disease in a crescentic transformation is a remote theoretical possibility if one of the light chains is found to be restricted. Lack of powdery deposits in ultrastructure excludes the latter.^[3]

Autoantibodies are usually polyclonal in nature, directed against NC1 domain of α 3 chain and α 5 chain of type IV collagen.^[1] Rarely, these antibodies are monoclonal with/without circulating antibodies. Savige *et al.* have described lambda light chain-mediated anti-GBM disease in a 77-year-old male.^[5] Similarly, there are anecdotal case reports of circulating monoclonal IgA-kappa antibodies causing severe renal failure and

Table 1: Postbiopsy laboratory investigations	
Serum protein electrophoresis	
Total protein (g/dl)	6.2
Serum albumin (g/dl)	3.3
Globulins (g/dl)	2.9
Albumin/globulin ratio	1.15
Serum immunofixation electrophoresis	
Immunoglobulin class	IgG
Light chain type	Kappa
Serum IgG (mg/dl)	1040
Free light chain assays	
Kappa light chain (mg/L)	108.0
Lambda light chain (mg/L)	45.5
Kappa/lambda ratio	2.3736
Bone marrow	4% plasma cells
Vasculitic profile	
Proteinase-3	Negative
Myeloperoxidase	Negative
Anti-GBM antibodies	
IF	Strong positive
ELISA (IU/ml)	>300

GBM: Glomerular basement membrane, IF: Immunofluorescence

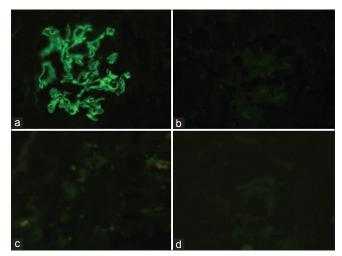

Figure 2: (a) Linear staining of IgG1 subclass along the capillary basement membranes (×40). (b-d) Negative staining with IgG2, IgG3, and IgG4 subclass, respectively (×40)

crescentic glomerulonephritis, monoclonal gammopathy of undetermined significance and Waldenstrom's macroglobulinemia,^[6,7] and recurrence in allograft.^[8,9] Our case is the first report demonstrating circulating IgG1-kappa monoclonal antibodies and anti-GBM crescentic glomerulonephritis with linear staining for monoclonal IgG1-kappa light chain restriction. Smoking, one of the known risk factors associated with autoantibody production, was noticed in this patient.

Coley et al. have recently described a patient with monoclonal IgG1-kappa anti-GBM antibody-related glomerulonephritis without a circulating antibody despite repeat testing by multiplex bead assay.^[10] Renal histology was that of diffuse endocapillary and exudative glomerulonephritis without crescents in twenty glomeruli sampled on first instance. Myeloma workup including serum and urine paraprotein, bone marrow biopsy, and serum-free light chain ratio were normal. He was treated with immunosuppressant drugs and had an indolent clinical course. An indicated repeat biopsy 9 years later demonstrated similar histology with solitary fibrocellular crescent and progressive glomerulosclerosis/ tubulointerstitial scarring. In contrast to this, our patient had aggressive presentation, 100% active circumferential crescents at the outset, demonstrable paraprotein in the serum, and altered serum-free light chain assay. Bone marrow in our case is similar to those described in previous cases of monoclonal anti-GBM nephritis.[5-10] The percentages of plasma cells were within the normal range (<10% plasma cells). In the scenario of focal crescents, it is very important to remember passive adsorption of IgG linear staining as highlighted by Colev et al.^[10] We can definitely exclude this possibility in our case by virtue of serum paraprotein and more importantly positive linear pattern for >1 antisera (IgG, IgG1, and kappa).

Spectrum of glomerular lesions associated with PCD includes MIDD, AL/AH amyloidosis, cryoglobulinemic glomerulonephritis, immunotactoid glomerulonephritis, and crystalloid glomerulopathy.^[2-4] However, production of monoclonal anti-GBM antibodies causing destruction of GBMs with crescentic transformation is rarely described. One would argue that our patient had two diseases simultaneously. Kappa light chain restriction in immunofluorescence was useful, and a common link between two diseases postulating causative factor.

In summary, we report an aggressive case of circulating monoclonal antibodies causing anti-GBM crescentic glomerulonephritis, adding to the expanding spectrum of glomerular lesions associated with PCD.

Acknowledgment

We sincerely thank Mrs. Tulasi Kumari, Mrs. Hema Nagaraj, and Mrs. Bindu for their outstanding technical support in histopathology section.

Financial support and sponsorship

Nil.

Conflicts of interest

There are no conflicts of interest.

References

- Fischer EG, Lager DJ. Anti-glomerular basement membrane glomerulonephritis: A morphologic study of 80 cases. Am J Clin Pathol 2006;125:445-50.
- 2. Herrera GA. Renal lesions associated with plasma cell dyscrasias: Practical approach to diagnosis, new concepts, and challenges. Arch Pathol Lab Med 2009;133:249-67.
- Nasr SH, Valeri AM, Cornell LD, Fidler ME, Sethi S, D'Agati VD, *et al.* Renal monoclonal immunoglobulin deposition disease: A report of 64 patients from a single institution. Clin J Am Soc Nephrol 2012;7:231-9.
- Nasr SH, Satoskar A, Markowitz GS, Valeri AM, Appel GB, Stokes MB, *et al.* Proliferative glomerulonephritis with monoclonal IgG deposits. J Am Soc Nephrol 2009;20:2055-64.
- Savige JA, Yeung SP, Bierre AR, Kincaid-Smith P. Lambda-light-chain-mediated anti-GBM disease. Nephron 1989;52:144-8.
- Maes B, Vanwalleghem J, Kuypers D, Van Damme B, Waer M, Vanrenterghem Y. IgA antiglomerular basement membrane disease associated with bronchial carcinoma and monoclonal gammopathy. Am J Kidney Dis 1999;33:E3.
- Gandhi S, Little MA, Farrington K. Waldenstrom's macroglobulinemia presenting as Goodpasture's syndrome. Ren Fail 2004;26:591-6.
- Borza DB, Chedid MF, Colon S, Lager DJ, Leung N, Fervenza FC. Recurrent Goodpasture's disease secondary to a monoclonal IgA1-kappa antibody autoreactive with the alpha1/alpha2 chains of type IV collagen. Am J Kidney Dis 2005;45:397-406.
- Fervenza FC, Terreros D, Boutaud A, Hudson BG, Williams RA Jr., Donadio JV Jr., *et al.* Recurrent Goodpasture's disease due to a monoclonal IgA-kappa circulating antibody. Am J Kidney Dis 1999;34:549-55.
- Coley SM, Shirazian S, Radhakrishnan J, D'Agati VD. Monoclonal IgG1κ anti-glomerular basement membrane disease: A case report. Am J Kidney Dis 2015;65:322-6.