# Vamsidhar Veeranki<sup>1</sup>, Narayan Prasad<sup>1</sup>, Shadab Hussain<sup>1</sup>, Manas Ranjan Patel<sup>1</sup>, Ravi Shankar Kushwaha<sup>1</sup>, Jeyakumar Meyyappan<sup>1</sup>, Vinita Agarwal<sup>2</sup>, Manoj Jain<sup>2</sup>, Riti Yadav<sup>2</sup>

Departments of <sup>1</sup>Nephrology and Renal Transplantation and <sup>2</sup>Pathology, Sanjay Gandhi Post Graduate Institute of Medical Sciences, Lucknow, Uttar Pradesh, India

## Corresponding author:

Prof. Narayan Prasad, Department of Nephrology, Sanjay Gandhi Postgraduate Institute of

Medical Sciences, Lucknow - 226 014, Uttar Pradesh, India. E-mail: narayan.nephro@gmail.com

## References

- Desai S, Desai P. Changes in renal clearance and renal tubular function in albino mice under the influence of Dichlorvos. Pesticid Biochem Phys 2008;91:160-9.
- Hou Y, Zeng Y, Li S, Qi L, Xu W, Wang H, et al. Effect of quercetin against dichlorvos induced nephrotoxicity in rats. Exp Toxicol Pathol 2014;66:211-8.
- Ruiz-Suárez LE, Castro-Chan RA, Rivero-Pérez NE, Trejo-Acevedo A, Guillén-Navarro GK, Geissen V, et al. Levels of organochlorine pesticides in blood plasma from residents of malaria-endemic communities in Chiapas, Mexico. Int J Environ Res Public Health

2014:11:10444-60.

- Jacobson MH, Wu Y, Liu M, Kannan K, Li AJ, Robinson M, et al. Organophosphate pesticides and progression of chronic kidney disease among children: A prospective cohort study. Environ Int 2021;155:106597.
- Holliday MW Jr, Li Q, Bustamante EG, Niu J, Huang L, Espina IM, et al. Potential mechanisms involved in chronic kidney disease of unclear etiology. Clin J Am Soc Nephrol 2022;17:1293-304.
- Garcia-Repetto R, Martinez D, Repetto M. Coefficient of distribution of some organophosphorous pesticides in rat tissue. Vet Hum Toxicol 1995;37:226-9.

This is an open access journal, and articles are distributed under the terms of the Creative Commons Attribution-NonCommercial-ShareAlike 4.0 License, which allows others to remix, tweak, and build upon the work non-commercially, as long as appropriate credit is given and the new creations are licensed under the identical terms.

**How to cite this article:** Veeranki V, Prasad N, Hussain S, Patel MR, Kushwaha RS, Meyyappan J, *et al.* Severe and Recurrent Acute Kidney Injury Following Dichlorvos Exposure – A Case Report. Indian J Nephrol. 2024;34:263–5. doi: 10.4103/ijn. ijn 158 23

**Received:** 26-04-2023; **Accepted:** 15-09-2023; **Online First:** 27-11-2023; **Published:** 28-05-2024

**DOI:** 10.4103/ijn.ijn\_158\_23



# A Case of Infected Renal Cyst Complicated by Renal Vein Thrombosis

## **Abstract**

Renal vein thrombosis (RVT) is not an uncommon condition in patients occurring nephrotic syndrome. Renal cyst by bacterial infection is also rare. Only one case for RVT complicated with infected renal cyst is reported in the English literature. A 78-year-old female was admitted for fever and drowsy mentality for 4 days. Contrast-enhanced computed tomography (CECT) of the abdomen showed 3.7 cm sized irregular shaped exophytic cyst well enhanced in left kidney upper pole and the left RVT. The culture of cystic fluid revealed Klebsiella pneumoniae. Our patient was effectively treated with antibiotics for 8 weeks and anticoagulant for 12 weeks. At 12-week follow-up, CECT of the kidney showed decreased cyst and nearly disappeared RVT. The possibility of RVT in patients with renal cyst infection by bacteria warrants consideration.

Keywords: Bacterial infection, renal cyst, renal vein thrombosis

# Introduction

Renal vein thrombosis (RVT) is a life-threatening condition that commonly occurs with nephrotic syndrome including membranous glomerulonephritis, trauma, aortic aneurysms, oral contraceptives, and malignancies.<sup>1,2</sup> RVT resulting from kidney infections is extremely rare.<sup>3,4</sup> Renal cysts are commonly detected on imaging; one study reported that more than half of patients aged ≥50 years had at least one renal cyst.<sup>5</sup> Infected renal cysts occur in approximately 2.5% of cases.<sup>6</sup> Only one case of an infected renal cyst complicated by RVT has been reported in the literature.<sup>7</sup>

## **Case Report**

A 78-year-old female was admitted with fever and drowsiness for the past 4 days. Her medical history included hypertension and diabetes mellitus for the past 20 years, which was well-controlled. There was no family history

suggestive of thromboembolic disorders. She was on 5 mg of amlodipine, 160 mg of valsartan, 5 mg of linagliptin, and 1000 mg of metformin.

Her initial vital signs were blood pressure, 170/85 mmHg; heart rate, 95 beats/min; respiratory rate, 20 breaths/min; and temperature, 38.5°C. There were no abnormalities in her heart and lung sound. Vague left-sided costovertebral angle tenderness was noted. There was no edema or skin changes and her neurologic examination was normal.

Laboratory tests showed a white blood cell count of 9.37 × 10³/mm³ with 81.8% neutrophils, hemoglobin of 9.1 g/dL, and platelet count of 264 × 10³/mm³. The blood biochemistry profile was: proteins, 6.4 g/dL; albumin, 3.2 g/dL; cholesterol, 156 mg/dL; blood urea nitrogen, 17.5 mg/dL; and creatinine, 0.87 mg/dL. Her C-reactive protein (CRP) level was 78.3 mg/L and HbA1c was 7.2%. Plasma proteins C and S, and anti-thrombin III, anti-phospholipid, and anti-cardiolipin antibodies were either normal or negative. Urinalysis revealed

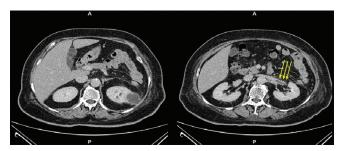

Figure 1: CECT images showing a 3.7 cm sized exophytic cystic mass-like lesion with an irregular margin in the left kidney upper pole and left RVT (long yellow arrows).

no proteins, 1 + blood on a dipstick, 10–29 red blood cells, and 5–9 white blood cells per high-power field. Urine and blood cultures showed no bacterial growth.

Contrast-enhanced computed tomography (CECT) of the abdomen was done immediately to detect the focus of infection; a 3.7 cm irregular exophytic cyst was observed with an enhancement of the upper pole of the left kidney. The left renal vein was dilated and thrombosed [Figure 1]. Ultrasound-guided cystic aspiration was performed and approximately 7 mL of greenish pus was analyzed and cultured. The cystic fluid culture yielded *Klebsiella pneumoniae*, which was sensitive to ciprofloxacin.

The patient was treated with intravenous ciprofloxacin (400 mg/day) and apixaban (2.5 mg bid) for the initial 2 weeks. Her fever subsided on the fourth day of hospitalization, with a gradual reduction in her CRP level. Oral ciprofloxacin (250 mg bid) was subsequently administered for another 6 weeks. Apixaban was continued for 12 weeks. At the 12-week follow-up exam, CECT of the kidney showed near-complete resolution of the RVT and a decrease in the size of the renal cyst [Figure 2]. The patient remains on follow-up through our outpatient department, with no recurrence of fever and normal CRP levels after 1 year.

#### **Discussion**

This case was significant because life-threatening RVT may complicate infected renal cysts. Renal cysts can become infected by direct cyst penetration during biopsies or surgical procedures, hematogenous spread of infection, and local extension from an infected collecting system or infected renal parenchyma. 8,9 Initial management against cyst infection includes intravenous lipid-soluble antibiotics, such as fluoroquinolones. Cyst drainage is usually recommended in cases resistant to antibiotics, large infected cysts (>5 cm in diameter), and severe cyst infections. 9 Only aspiration was performed to acquire cystic fluid for culture in our case. As a result, the infected renal cyst was treated with appropriate antibiotics for 6 weeks and cyst aspiration, without the need for further drainage or surgical intervention.

RVT may have been caused by an endotoxin-induced procoagulant state in our patient.<sup>10</sup> Bacterial endotoxins are lipopolysaccharides found in the cell walls of Gram-negative bacteria that can induce endothelial surface changes and

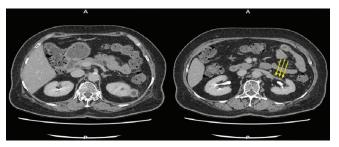

**Figure 2:** Follow-up CT scan after 12-week treatment showing decreased size (2.3 cm) of a renal cyst with a thickened wall on the left kidney and nearly complete resolution of the left RVT (long yellow arrows).

stimulate the expression of tissue factor, a procoagulant molecule that significantly enhances the activity of coagulation factors VIIa and Xa. Endotoxins also augment the production of the fibrinolytic inhibitor plasminogen activator inhibitor-1 by endothelial cells. <sup>10</sup> These mechanisms may be responsible for RVT caused by infected renal cysts.

A previous study reported a case of an infected renal cyst complicated by RVT that was treated using antibiotics, cyst drainage, sclerotherapy, and thrombolytic therapy. In our case, the cyst was not drained because the patient responded well to conservative treatment. Oral factor Xa inhibitors have been reported in a patient with RVT, nephrotic syndrome, and pulmonary embolism. Our case was the first to use factor Xa inhibitors for the treatment of RVT associated with a bacterial renal infection.

#### Conclusion

In conclusion, physicians recognize that RVT could be complicated by an infected renal cyst, and co-administration of a factor Xa inhibitor and targeted antibiotics for a long duration is necessary for the resolution of two diseases.

## Ethics approval and consent to participate

We respected all patients' rights to privacy and protected their identities. The study protocol was approved by the Institutional Review Board of Gyeongsang National University Hospital (IRB no. 2022-11-023). All individual information was de-identified. Informed consent was obtained from the patient to write and publish her case as a case report.

## **Conflicts of interest**

There are no conflicts of interest.

## Junha Ryu<sup>1</sup>, Seolje Lee<sup>1</sup>, Tae W. Lee<sup>1</sup>, Eunjin Bae<sup>1,2,3</sup>, Dong J. Park<sup>1,2,3</sup>

<sup>1</sup>Department of Internal Medicine, Gyeongsang National University Changwon Hospital, Changwon, <sup>2</sup>Department of Internal Medicine, Gyeongsang National University College of Medicine, Jinju, <sup>3</sup>Institute of Medical Science, Gyeongsang National University, Jinju, South Korea

### Corresponding author:

Prof. Dong J. Park, Department of Internal Medicine, Gyeongsang National University Changwon Hospital and Gyeongsang National University College of Medicine, 11 Samjungja-ro Sungsan-gu, Changwon, 51472, Republic of Korea. E-mail: drpdj@naver.com

## **References**

- Llach F, Arieff Al, Massry SG. Renal vein thrombosis and nephrotic syndrome: A prospective study of 36 adult patients. Ann Intern Med 1975;83:8-14.
- Markowitz GS, Brignol F, Burns ER, Koenigsberg M, Folkert Renal VW. Renal vein thrombosis treated with thrombolytic therapy: Case report and brief review. Am J Kidney Dis 1995;25:801-6.
- Clark RA, Wyatt GM, Colley DP. Renal vein thrombosis: An underdiagnosed complication of multiple renal abnormalities. Radiology 1979;132:43-50.
- Mitchell DG, Friedman C, Druy EM, Swanberg LE, Phillips M. Xanthogranulomatous perinephritis: Unusual cause of renal vein and vena caval thrombosis. Urol Radiol 1985;7:35-8.
- McHugh K, Stringer DA, Hebert D, Babiak CA. Simple renal cysts in children: Diagnosis and follow-up with US. Radiology 1991:178:383-5.
- de Lichtenberg MH, Nielsen OS. Infected renal cyst simulating acute abdomen. Case report. Acta Chir Scand 1989;155:135.
- Toprak U Erdoğan A Akar E Karademir AM. Infected renal cyst: Unusual cause of renal vein thrombosis. Eur J Rad Extra 2005;55:97-9.
- Takeuchi N, Fujimura M, Sekita N, Suzuki H, Mikami K. An infected renal cyst communicating with the urinary tract: A case

- report (Article in Japanese). Hinyokika Kiyo 2014;60:485-8.
- Suwabe T. Cyst infection in autosomal dominant polycystic kidney disease: Our experience at Toranomon Hospital and future issues. Clin Exp Nephrol 2020;24:748-61.
- Libby P, Simon DI. Inflammation and thrombosis: The clot thickens. Criculation 2001;103:1718-20.
- 11. Shimad Y, Nagaba Y, Hagaba H, Kamata M, Murano J, et al. Edoxaban was effective for treating renal vein thrombosis in a patient with nephritic syndrome. Intern Med 2017;56:2307-10.

This is an open access journal, and articles are distributed under the terms of the Creative Commons Attribution-NonCommercial-ShareAlike 4.0 License, which allows others to remix, tweak, and build upon the work non-commercially, as long as appropriate credit is given and the new creations are licensed under the identical terms.

**How to cite this article:** Ryu J, Lee S, Lee TW, Bae E, Park DJ. A Case of Infected Renal Cyst Complicated by Renal Vein Thrombosis. Indian J Nephrol. 2024;34:265–7. doi: 10.4103/ijn.ijn 289 23

Received: 05-07-2023; Accepted: 14-07-2023; Online First: 06-11-2023; Published: 28-05-2024

DOI: 10.4103/ijn.ijn\_289\_23



# An Abysmal Quadrad: A Rare Case of Ankylosing Spondylitis, Ulcerative Colitis, and Takayasu Aortoarteritis Complicated by Secondary Renal Amyloidosis

#### **Abstract**

Ankylosing Spondylitis (AS) is a chronic inflammatory arthritis that typically manifests in young males and may present with extraarticular manifestations. Takayasu aortoarteritis (TA) is a large vessel vasculitis that predominantly affects young and middle-aged females. Despite the limited number of studies examining the potential association between these two diseases, we report a unique case of an individual with ankylosing spondylitis and ulcerative colitis who subsequently developed Takayasu aortoarteritis. This progression ultimately led to the development of secondary renal amyloidosis, attributed to a combination of inflammatory pathologies.

**Keywords:** Ankylosing spondylitis, amyloidosis, Takayasu, vasculitis, aortoarteritis

### Introduction

Ankylosing spondylitis (AS) is a chronic inflammatory disorder primarily affecting the axial skeleton. It is strongly associated with human leukocyte antigen (HLA) B27 and related conditions such as inflammatory bowel disease (IBD), reactive arthritis, and uveitis. Takayasu aortoarteritis (TA) is a large vessel vasculitis that primarily affects the aorta and its major branches. In this report, we present a rare case of a young male with AS and ulcerative colitis (UC), who later developed TA, the combination of which culminated into renal amyloidosis (RA).

## **Case Report**

An 18-year-old male patient presented with a chronic history of low back pain and stiffness in the hips. On examination, the dorsolumbar spine showed limited ante- and lateral flexion [see Table 1 for detailed investigations]. He was diagnosed with AS and initiated on nonsteroidal anti-inflammatory drugs (NSAIDs) and

physiotherapy. After 3 months, he developed frequent episodes of loose stools and fever. Colonoscopy revealed ulcers in the sigmoid colon, along with loss of vascular pattern in the transverse and ascending colon, with colonic biopsy showing cryptitis, crypt abscess, and crypt loss, consistent with UC. Treatment with sulfasalazine and prednisolone (1 mg/kg/d) was initiated, which was tapered after achieving disease remission.

Two years later, the patient presented with sudden-onset transient blurring of vision in the left eye with headache. Investigations showed raised inflammatory markers. Eye examination showed no signs of uveitis. A thorough physical examination revealed a blood pressure (BP) difference between the left arm (124/78 mmHg) and the right arm (150/90 mmHg), with low pulse volume in the left arm and a bruit over the left common carotid artery (CCA). Magnetic resonance (MR) aortography [Figure 1] showed wall thickening and enhancement in the aortic arch (AoA), descending thoracic aorta (DTA), and upper abdominal