- et al. Acute renal infarction: A case series. Clin J Am Soc Nephrol 2013;8:392–8.
- Oh YK, Yang CW, Kim YL, Kang SW, Park CW, Kim YS, et al. Clinical characteristics and outcomes of renal infarction. Am J Kidney Dis 2016;67:243–50.
- Hoxie HJ, Coggin CB. Renal infarction: Statistical study of two hundred and five cases and detailed report of an unusual case. Arch Intern Med 1940;65:587–94.
- Hritani A, Jo-Hoy F, Siddiqi A, Baldeo C, Poenariu A. Acute renal infarction pathogenesis and atrial fibrillation: Case report and literature review. World J Nephrol Urol 2016;5:11–5.
- Hedhli H, Ouanes Y, Bibi M, Mraddeli K, Benrhouma S, Nouira Y. Idiopathic renal infarction: A new case report. Urol Case Rep 2021;39:101752.

 Gierula M, Ahnström J. Anticoagulant protein S—New insights on interactions and functions. J Thromb Haemost 2020;18:2801–11.

This is an open access journal, and articles are distributed under the terms of the Creative Commons Attribution-NonCommercial-ShareAlike 4.0 License, which allows others to remix, transform, and build upon the work non-commercially, as long as appropriate credit is given and the new creations are licensed under the identical terms.

**How to cite this article:** Mathews DS, George N, Jeyasekharan R. A Case of Acute Renal Infarct Secondary to Protein S Deficiency. Indian J Nephrol. 2025;35:292-4. doi: 10.25259/ijn\_522\_23

Received: 24-11-2023; Accepted: 04-12-2023; Online First: 10-06-2024; Published: 25-02-2025

DOI: 10.25259/ijn\_522\_23



# Bones, Stones, and Hematuria - Connecting the Dots

#### **Abstract**

We report a 12 yr old boy who presented with recurrent gross hematuria, polyuria and rickets with growth failure. Investigations showed bilateral renal calculi with small kidneys on ultrasonography along with hypercalciuria; hypomagnesemia and reduced kidney function. His younger sibling also had nephrocalcinosis hypomagnesemia. The genetic analysis done in view of recurrent renal calculi with chronic kidney disease showed a homozygous missense variant (c.392G>A) at exon 4 of CLDN 16 gene suggestive of Familial hypomagnesemia with hypercalciuria and nephrocalcinosis (FHHNC). The younger sibling had a similar homozygous mutation and the parents were heterozygous carriers.

Keywords: FHHNC, Hypercalciuria, Hypomagnesemia, Recurrent gross hematuria, Rickets

### Introduction

There are various causes of recurrent kidney stones in pediatric population, such as adenine phosphoribosyltransferase (APRT) deficiency, cystinuria, Dent disease, familial hypomagnesemia with hypercalciuria and nephrocalcinosis (FHHNC), and primary hyperoxaluria (PH). Lack of recognition can result in delays in treatment. Here, we report a 12-year-old boy with recurrent gross hematuria, polyuria, and rickets with growth failure, with a similar history in a younger sibling.

### **Case Report**

A 12-year-old boy, the first born of a nonconsanguineous marriage, presented with a history of recurrent gross painless hematuria since last 4 years. There was a history of nocturia and constipation in the child from early infancy with poor weight and height gain and bowing of the legs. Two years back, the child had sustained a fracture of the distal end of the radius on trivial trauma. His investigations had shown severe hypocalcemia with radiological features of rickets and renal calculi on ultrasound of the kidneys. The younger sibling also had a history of painless gross hematuria.

Examination revealed weight and height below the third centile as per the Indian Academy of Pediatrics (IAP) growth charts.<sup>2</sup> Pallor and bilateral genu valgum were present. His investigations showed deranged renal

function tests with hypocalcemia, hypomagnesemia, and hypercalciuria [Table 1]. There was bilateral nephrolithiasis on ultrasound of the kidneys and urinary tract [Figure 1]. The laboratory investigations in the younger sibling showed similar results, except that he had an estimated creatinine clearance of 75 ml/min/m².

Suspecting an underlying genetic etiology, whole exome sequencing was ordered, which showed a novel homozygous missense mutant C.392G>A at exon 4 of CLDN 16 gene, suggestive of FHHNC. Sanger sequencing showed a heterozygous mutation in parents and a homozygous mutation at a similar location in the younger sibling [Figure 2].

### **Discussion**

Children with recurrent stone disease have been reported to have underlying metabolic cause with progression to chronic kidney disease (CKD).<sup>3</sup> Our patient was detected to have FHHNC by whole exome sequencing.

FHHNC, a rare autosomal recessive disease is of two types I and II, which occur due to mutation of *CLDN 16* and *CLDN 19* genes present on chromosomes 3q27 and 1p34.2, respectively. The mutations are responsible for the defective production of claudin proteins 16 and 19, respectively.<sup>4</sup> These proteins that are expressed in the tight junction of the thick ascending limb of the loop of Henle play an important role in the paracellular transport

Table 1: Investigations of the index patient and his sibling

Investigations	Index patient	Younger sibling
Hemogram	9.8/6400/2.9	10
Urine routine	RBC 15-20	RBC
	WBC 10-15	WBC
Serum electrolytes	137/3.8/116	140/4
Serum urea	49/2.23	20/0.6
Serum creatinine	eGFR: 24	eGFR: 75
VBG	7.21/34/13.6	7.26/36/14
UCCR	0.7 mg/mg	0.9
UPCR	2.54 mg/mg	1.8
Serum Mg	1.8 (normal range {NR}: 1.7–2.2)	0.9
Serum Ca/PO <sub>4</sub> /ALP	7.6/3.6/307	8.7/3.8/290
Vit. D3/serum parathyroid hormone PTH	30/189 (NR: 70-110)	28/190

ALP: Alkaline phosphatase, eGFR: estimated glomerular filtration rate, RBC: Red blood cells, WBC: White blood cells, NR: Normal range, Ca: Calcium, PO4: Phosphorus, ALP: Alkaline phosphatase, PTH: Parathormone, UCCR: Urine calcium creatinine ratio, UPCR: Urine protein creatinine ratio, VBG: Venous blood gas, Mg: Magnesium.

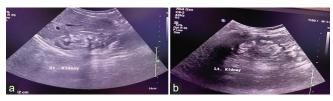

**Figure 1:** (a and b) Ultrasonographic images of both the kidneys of the index patient showing small-sized kidneys with bilateral nephrolithiasis.

of calcium and magnesium with the help of electropositive luminal gradient facilitated by sodium potassium chloride cotransporter (NKCC2) and renal outer medullary potassium (ROMK) channels and Na/K ATPase pump.

The clinical presentation can be in the form of polyuria, nephrolithiasis, recurrent urinary tract infections, growth retardation, and rickets, similar to that observed in our index patient. Investigations show hypomagnesemia with magnesuria and hypercalciuria. Other findings include nephrocalcinosis, mild normal anion gap metabolic acidosis, hyperuricemia, and hyperparathyroidism, which are characteristically inappropriate to the degree of CKD and hypomagnesemia. About one-third of children can progress to end-stage renal disease (ESRD) by the second decade of life.<sup>4</sup> Our patient had normal magnesium levels with progression to CKD IV. This can be because of the advanced stage of the kidney disease, which results in decreased filtered load of magnesium reaching the tubules. The younger sibling showed a low serum magnesium level of 0.9 mg/dl.

In our patient, a novel missense variant was identified at exon 4 of *CLDN 16* gene. The mutation occurs due to the substitution of glutamic acid by glycine at codon 131 (p.Gly131Glu). The variant has not been reported in 1000 genomes, gnomAD (v3.1), gnomAD (v2.1), and TOPMed databases and has a minor allelic frequency of 0.0009% in our databases. The younger sibling also had a similar

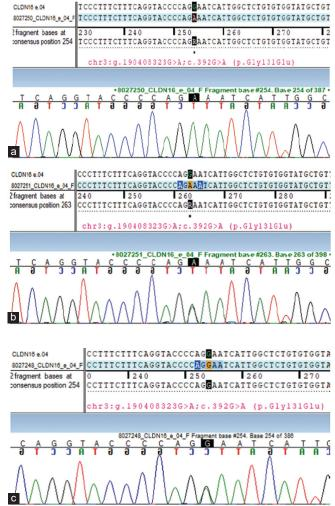

Figure 2: (a) Sanger sequencing of the younger sibling. (b) Sanger sequencing of the mother. (c) Sanger sequencing of the father. Colored lines indicate different nucleotides in the DNA sequence: red: Nucleotide T, green: Nucleotide A, blue: Nucleotide C, black: Nucleotide G.

mutation at exon 4. This is the first case report from India with a novel mutation. Where a complete genetic evaluation has been done of both the siblings and the parents to confirm the diagnosis of FHHNC.

A previous report identified this mutation in exon 2.5 A study from AIIMS identified another novel mutation in two unrelated patients.6 Another case report showed a mutation c.620G>A at exon 4 in one of the siblings.1 Treatment involves magnesium and citrate supplementation and thiazides to reduce hypercalciuria. However, kidney transplant is the definitive treatment.

Our case report highlights the need to thoroughly investigate children with recurrent kidney stones as many can have underlying metabolic and genetic defects which can lead to progression to CKD.

**Declaration of patient consent:** The authors certify that they have obtained all appropriate patient consent.

**Conflicts of interest:** There are no conflicts of interest.

# Madhura P. Fadnis<sup>1,2</sup>, Vijay Kalrao<sup>1</sup>, Suprita Kalra<sup>3,4</sup>, Suchi Acharya<sup>4</sup>

¹Pediatrics and ²Pediatric Nephrologist, Bharati Hospital and Research Centre, Pune, Maharashtra, ³Pediatrics and ⁴Pediatric Nephrologist, Command Hospital, Pune, Maharashtra, India

Corresponding author:

Madhura P. Fadnis, Bramha 503, Om Trimurti Society, Sinhagad Road Pune, Maharashtra, India. E-mail: madhura.fadnis1@gmail.com

### References

- Margabandhu S, Doshi M. Familial hypomagnesemia, hypercalciuria and nephrocalcinosis with novel mutation. Indian J Nephrol 2019;29:57-61.
- 2. Parekh BJ, Khadilkar V. Pediatrician-friendly IAP growth charts for children aged 0-18 years. Indian Pediatr 2020;57:997-8.
- Edvardsson VO, Goldfarb DS, Lieske JC, Beara-Lasic L, Anglani F, Milliner DS, et al. Hereditary causes of kidney stones and chronic kidney disease. Pediatr Nephrol 2013;28:1923-42.
- Claverie-Martin F. Familial hypomagnesaemia with hypercalciuria and nephrocalcinosis: Clinical and molecular characteristics. Clin Kidney J 2015;8:656-64.
- Agarwal P, Anand K, Gupta S, Chadha N, Pruthi PK. POS-084 a rare genetic disorder presenting as recurrent urinary tract infection in children. Kidney Int Rep 2022;7:s35.
- Mathew G, Khandelwal P, Thergaonkar R, Sinha A, Hari P, Bagga A. Novel pathogenic variant causing familial hypomagnesemia with hypercalciuria and nephrocalcinosis. Asian J Pediatr Nephrol 2020;3:31.

This is an open access journal, and articles are distributed under the terms of the Creative Commons Attribution-NonCommercial-ShareAlike 4.0 License, which allows others to remix, transform, and build upon the work non-commercially, as long as appropriate credit is given and the new creations are licensed under the identical terms.

**How to cite this article**: Fadnis MP, Kalrao V, Kalra S, Acharya S. Bones, Stones, and Hematuria - Connecting the Dots. Indian J Nephrol. 2025;35:294-6. doi: 10.25259/ijn 531 23

**Received:** 03-12-2023; **Accepted:** 07-12-2023; **Online First:** 10-06-2024; **Published:** 25-02-2025

**DOI:** 10.25259/ijn\_531\_23



# **Radiation-Induced Renal Artery Stenosis**

We present a case of a 33 year old male presenting with uncontrolled hypertension, requiring four drugs and renal dysfunction. Investigations revealed calcific atherosclerosis of abdominal aorta and bilateral renal artery stenosis. He had received radiotherapy for abdominal Non-Hodgkin's lymphoma 14 years ago. Transluminal angioplasty was done on the right side resulting in improved renal function and normalization of blood pressure. Radiotherapy for intra-abdominal malignancy induces atherosclerosis process in arteries within field of irradiation and they manifest after many years of the initial insult.

Keywords: Accelerated atherosclerosis, Hypertension, Percutaneous angioplasty, Radiation, Renal artery stenosis, Renal dysfunction

### Introduction

Radiation therapy, either alone or with chemotherapy and surgery is a part of most protocols for cancer treatment. The literature describes the incidence of accelerated atherosclerosis post radiation to be upto 40%. We report a case of radiation induced renal artery stenosis (RAS) presenting 14 years after the treatment.

## **Case Report**

A 33-year old male presented to our department with complaints of uncontrolled hypertension and renal dysfunction. His past medical records showed that in 2002

he noticed multiple painless swelling over medial aspects of thighs, left calf and axillary region, skin nodules over anterior abdominal wall and weight loss. Abdominal ultrasound showed multiple lymph nodes. Bone marrow was uninvolved. The thigh lesion was biopsied, diagnosed as stage IV B lymphoblastic lymphoma and received chemotherapy with MCP-842 regimen and four cycles of MCP-841 for the same. Involved field radiotherapy (IFRT) to the bilateral thigh and abdomen, pelvis was given for a soft tissue lobulated mass 2.4 cm × 2.2 cm × 2.1 cm in the splenorenal region anterior to the left kidney with a total dose of 4500 Gy in 25 fractions over 37 days. No recurrence on follow up. Renal function and blood pressure monitoring on OPD visits were normal