

Spontaneous Intravascular Cephalad Migration of Tunneled Cuffed Catheter – An Unusual Late Complication and Role of Re-Imaging

Tunneled cuffed catheter (TCC) is an important mode of vascular access for hemodialysis (HD) and is notable for high success rate, safety and immediate usability for HD. Beside immediate complications of insertion like mispositioning, failure to function, hemothorax, pneumothorax, prolonged exit site bleeding, surgical site infections, cardiovascular arrythmia and collapse, the commonly encountered delayed complications of TCC are: blockage, slippage, thrombosis, central venous stenosis, stuck catheter during removal, catheter exitsite and catheter-related blood stream infections.^{1,2} It is unusual for catheter to migrate spontaneously late after insertion. A 71-year-old obese male with diagnosis of type 2 diabetes mellitus, hypertension, obstructive sleep apnea was initiated on HD with a TCC due to complications of end stage renal disease. Appropriate patient consent was obtained. TCC was inserted under real-time USG guidance with no procedure related complications, normal catheter position [Figure 1a] and adequate blood flow for dialysis was achieved with normal inflow and outflow. The patient continued to receive twice-weekly HD until 5 weeks post insertion when outflow from the catheter ceased from both venous and arterial ports, but inflow was normal. A repeat X-ray and later a CT showed the catheter migrated upward into IJV [Figure 1b-c]. The TCC was subsequently removed.

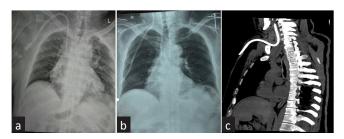

Figure 1: (a) Chest X ray showing normal position of TCC after insertion. (b) Chest X ray Showing cephalad migrated TCC. (c) CT Showing cephalad migration of TCC into IJV with tip lying at C2 vertebral level. TCC: Tunneled cuffed catheter, CT: Computerised tomography, IJV: Internal jugular vein, C2: Second cervical vertebra.

Cephalad migration of catheter immediate post insertion has been reported earlier in the literature.³ But delayed migration could be a rarity. Our current case highlights this rare occurrence of delayed cephalad migration of TCC and also the importance of the need of re-imaging whenever encountered with non/poorly functioning TCC.

Conflicts of interest

There are no conflicts of interest.

Ajay Jaryal¹, Sanjay Vikrant², Varun Bansal³, Akanksha², Sajal Sharma², Riya Aneja²

Departments of ¹Medicine, ²Nephrology, ³Radiodiagnosis, AIIMS, Bilaspur, Himachal Pradesh, India

Corresponding author: Ajay Jaryal, Department of Medicine, AllMS, Bilaspur, Himachal Pradesh, India. E-mail: drajayjaryal@gmail.com

References

- Jaryal A, Vikrant S, Singh R, Chauhan N, Sharma D, Kumar A. POS-578. Short term outcomes of tunneled cuffed catheters- A single center experience. Kidney Int Rep 2021;6:S254–5.
- Jaryal A, Mahajan K, Vikrant S, Sharma D, Dhaulta P, Singh R. Removal of "stuck tunneled hemodialysis catheter" by hong's technique: PUB152. J Am Soc Nephrol 2022;33:926.
- Kumar A, Singh R. Cephalad migration of tunneled-cuffed catheter: The importance of post procedure imaging. Kidney Dial 2022:2:443–5.

This is an open access journal, and articles are distributed under the terms of the Creative Commons Attribution-NonCommercial-ShareAlike 4.0 License, which allows others to remix, tweak, and build upon the work non-commercially, as long as appropriate credit is given and the new creations are licensed under the identical terms.

How to cite this article: Jaryal A, Vikrant S, Bansal V, Akanksha, Sharma S, Aneja R. Spontaneous Intravascular Cephalad Migration of Tunneled Cuffed Catheter – An Unusual Late Complication and Role of Re-Imaging. Indian J Nephrol. doi: 10.25259/ JJN 264 2024

Received: 29-05-2024; Accepted: 01-06-2024 Online First: 22-08-2024; Published: ***

DOI: 10.25259/IJN_264_2024

