Unusual association of a positive pANCA pauci-immune extracapillary glomerulonephritis in a lupus patient

Sir

We report a case of pauci-immune proliferative and crescentic glomerulonephritis in a 22-year-old female with systemic lupus erythematous (SLE) who was admitted because of a rapidly progressive glomerulonephritis syndrome. On admission, the patient had generalized edema, a blood pressure of 130/80 mmHg and anuria. There were no extra-renal signs.

Investigations showed a serum creatinine of 15.2 mg/dl, hemoglobin of 6.9 g/dl, a lymphopenia (900/cumm), low serum complement C_3 concentration of 20 (50-120 mg/dl), positive antinuclear antibodies at 1/640 with homogenous fluorescence, and positive anti-DNA antibodies >300 UI/ml.

Renal histology included 23 glomeruli, there was extracapillary proliferation with circumferential crescents in 13 glomeruli and one obsolescent glomerulus [Figure 1].

Immunofluorescence (IF) examination of the kidney biopsy did not reveal any significant deposit of immunoglobulins and complement. Anti-myeloperoxidase (MPO) antibodies were positive at 212 UI/ml by enzymelinked immunosorbent assay (ELISA).

Immunosuppressive treatment included corticosteroids and intravenous cyclophosphamid. The renal evolution was characterized by a persistent anuria for 45 days. A progressive amelioration of renal function led to a

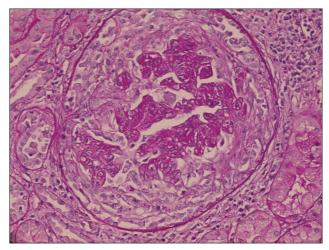

Figure 1: Circumferential extracapillary crescent with flocculus crushing (H and E, ×400)

serum creatinine of 1.7 mg/dl one year after initial treatment with a persistent proteinuria of 2. 4 g/24 hours.

Approximately 20% of patients with SLE have antineutrophil cytoplasmic autoantibodies (ANCA) positivity by indirect IF (IIF), mainly with a perinuclear pattern (p-ANCA).^[1] ANCA seropositivity by ELISA is less frequent and the target antigens are most commonly lactoferrin, cathepsin G, and MPO.^[1]

There are conflicting reports on the significance of ANCA positivity in patients with SLE.^[1] SLE and lupus nephritis (LN) may promote neutrophil degranulation and facilitate ANCA autoantibody formation.^[2] Diffuse proliferative LN that contains little or no sub-endothelial deposits is rare.^[3] Underlying vasculitic lesions induced by ANCA antibodies were recently incriminated in the pathogenesis of these forms.^[4]

Nasr *et al.* reported 10 cases of LN with ANCA-associated glomerulonephritis, [2] the evolution of these patients after the treatment by corticosteroids and cyclophosphamid was marked by lethal infectious complications in three patients, complete remission in

six patients with a relapse in one case and resistance to treatment in one patient.

Nasr *et al.* evoked the probability of an overlap between lupus nephropathy and ANCA extracapillary glomerulonephritis and suggested to search systematically the positivity of ANCA by ELISA test in a lupus patient whenever renal histology shows extensive necrotizing lesions with a non-significant endocapillary proliferation and rare sub-endothelial deposits.^[2]

W. Fadili, N. H. Bassit, Z. E. Ghali, I. Laouad

Nephrology-Hemodialysis Department, UHC Mohamed VI, Caddi Ayad University, Marrakech, Morocco

Address for correspondence:

Dr. Wafaa Fadili, Nephrology-Hemodialysis Department, UHC Mohamed VI, Caddi Ayad University, Marrakech, Morocco. E-mail: safari77_a05@yahoo.fr

References

- Sen D, Isenberg DA. Antineutrophil cytoplasmic autoantibodies in systemic lupus erythematous. Lupus 2003;12:651-8.
- Nasr SH, D'Agati VD, Park HR, Sterman PL, Goyzueta JD, Dressler RM, et al. Necrotizing and crescentic lupus nephritis with antineutrophil cytoplasmic antibody seropositivity. Clin J Am Soc Nephrol 2008;3:682-90.
- Li FC, Hwang DY, Hung CC, Chen HC. Pauci-immune lupus nephritis: A case report. Kaohsiung J Med Sci 2008;24:531-5.
- Pradhan VD, Badakere SS, Bichile LS, Almeida AF. Antineutrophil cytoplasmic antibodies (ANCA) in systemic lupus erythematosus: Prevalence, clinical associations and correlation with other autoantibodies. J Assoc Physicians India 2004;52:533-7.

Access this article online	
Quick Response Code:	Website:
	www.indianjnephrol.org
	DOI:
回學所發展	10.4103/0971-4065.101274

Indian Journal of Nephrology July 2012 / Vol 22 / Issue 4 | 321