Acute Invasive Fungal Thyroiditis – A Catastrophic Event Post-Renal Transplant

Dear Editor,

Fungal thyroid infections are rare but more common in immunocompromised individuals. Mucormycosis, caused by Mucorales species, is aggressive and primarily affects those with conditions like diabetes, hematological malignancies, or organ transplants.^{1,2}

Mucorales spp. fungal thyroiditis is exceptionally rare with just 11 reported cases. Only two cases involved isolated thyroid disease: one in an Indian renal transplant patient and another in a Polish child with acute lymphoblastic leukemia.^{1,3}

A 60-year-old renal transplant patient on triple drug immunosuppression presented with progressive neck swelling. Despite an uneventful posttransplant period with stable graft function, he developed chronic graft rejection and rising serum creatinine levels. Subsequent neck swelling revealed thyroid involvement by mucormycosis. Emergent tracheostomy was performed due to bilateral recurrent laryngeal nerve involvement and acute respiratory distress. Total thyroidectomy showed extensive necrotic tissue [Figure 1a] and histopathology confirmed angioinvasive mucormycosis [Figure 1b and 1c]. Fungal stains revealed positive findings [Figure 1d]. Despite the initiation of systemic antifungal therapy, the patient succumbed to the disease within 2 days.

Invasive fungal infections, particularly in renal transplant recipients, pose diagnostic and therapeutic challenges. While Candida infections are common, invasive aspergillosis is highly fatal. Aspergillus is among the most frequent fungal infections of the thyroid, while mucormycosis is comparatively less prevalent.^{1,2} Mucormycosis involving the thyroid gland is rare and often diagnosed incidentally during postmortem examination.⁴ The thyroid's resistance to infection is attributed to various factors, including its vascular supply, capsule and high iodine content. Diagnosing mucormycosis is difficult, often mimicking other thyroid conditions. Prompt treatment, including early recognition and surgical resection is crucial for better survival.^{4,5} Despite efforts, mucormycosis mortality rates remain high, especially in cases of dissemination as seen in this patient.

This case underscores the need for swift diagnosis and aggressive treatment in isolated thyroid gland mucormycosis, a rare complication in transplant recipients under immunosuppressive therapy.

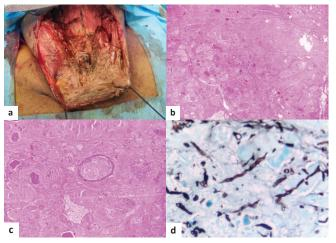

Figure 1: (a) Intra-operative image showing necrotic avascular field. (b) Photomicrograph showing abundant broad aseptate branched fungal hyphae and spores with necrotic slough (HE 100×). (c) Photomicrograph showing extensive angio-invasion (HE 200×). (d) Photomicrograph showing Grocott Methamine Silver (GMS) positive fungal hyphae (HE 200×).

Acknowledgements

We are grateful for the support of the laboratory staff at Dharamshila Narayana Superspeciality Hospital, New Delhi and the OT staff at MMI-NH Raipur.

Declaration of patient consent

The authors certify that they have obtained all appropriate patient consent.

Conflicts of interest

There are no conflicts of interest.

Garima Rawat¹, Hema Malini Aiyer², Aditi Shukla³, Sunil Dharmani⁴

Departments of ¹Pathology and ²Surgical Pathology, Dharamshila Narayana Superspeciality Hospital, New Delhi, Departments of ³ENT, ⁴Nephrology, MMI Narayana Superspeciality Hospital, Raipur, Chattisgarh, India.

Corresponding author:

Garima Rawat, Department of Pathology, Dharamshila Narayana Superspeciality Hospital, New Delhi, India. Email: garima3103@gmail.com

References

- 1. Goldani LZ, Zavascki AP, Maia AL. Fungal thyroiditis: An overview. Mycopathologia 2006;161:129–39.
- Mascarella MA, Schweitzer L, Alreefi M, Silver J, Caglar D, Loo VG, et al. The infectious thyroid nodule: A case report of mucormycosis associated with ibrutinib therapy. J Otolaryngol Head Neck Surg 2019;48:49.
- Spellberg B, Edwards J Jr, Ibrahim A. Novel perspectives on mucormycosis: Pathophysiology, presentation, and management. Clin Microbiol Rev 2005;18:556–9.

- Prasad N, Manjunath R, Bhadauria D, Marak RSK, Sharma RK, Agarwal V, *et al*. Mucormycosis of the thyroid gland: A cataclysmic event in renal allograft recipient. Indian J Nephrol 2018;28:232–5.
- Hamdi T, Karthikeyan V, Alangaden GJ. Mucormycosis in a renal transplant recipient: Case report and comprehensive review of literature. Int J Nephrol 2014;2014:950643.

This is an open access journal, and articles are distributed under the terms of the Creative Commons Attribution-NonCommercial-ShareAlike 4.0 License, which allows others to remix, tweak, and build upon the work non-commercially, as long as appropriate credit is given and the new creations are licensed under the identical terms.

How to cite this article: Rawat G, Aiyer HM, Shukla A, Dharmani S. Acute Invasive Fungal Thyroiditis – A Catastrophic Event Post-Renal Transplant. Indian J Nephrol. 2024;34:540-1. doi: 10.25259/IJN_92_2024

Received: 23-02-2024; Accepted: 04-03-2024; Online First: 10-06-2024; Published: 30-08-2024 DOI: 10.25259/IJN_92_2024



Hidden in Plain Sight—A Rare Presentation of Cystic Fibrosis with Pseudo-Bartter Syndrome

Dear Editor,

A three-month-old girl presented with persistent vomiting, failure to thrive and hearing loss. She was static at the birth weight of 3 kg. Investigations revealed hyponatremia (122 meq/L), hypokalemia (2.6 meq/L), hypochloremia (88 meq/L), hypocalcemia (6.8 mg%), and metabolic alkalosis (PH 7.6). Urine electrolytes showed low urine sodium and chloride (10.4 mmol/L and 47 mmol/L, respectively). Brainstem evoked response audiometry (BERA) confirmed bilateral severe hearing loss. Based on the above laboratory findings with sensorineural hearing loss, a diagnosis of Type 4A antenatal Bartter syndrome was made. Indomethacin was planned. A clinical exome test uncovered a homozygous mutation in the CFTR gene on exon 19, with the pathogenic variant of c3107C > T, consistent with the diagnosis of CF. The missense mutation has caused substitution of isoleucine for threonine at codon 1036. This was previously noted in a study done on Iranian patients and was described as a novel mutation.¹ She is being treated with supplements of salt and calcium, and cochlear implant is planned.

The incidence of pseudo bartter syndrome (PBS) in CF ranges from 12% - 16%.² Persistent vomiting is a distinctive warning sign for early identification. The mechanism is activation of renin angiotensin aldosterone system due to excessive loss of sodium chloride in sweat. This is in contrast to Bartter syndrome, where there is defective sodium reabsorption from the thick ascending limb of Henle.³ PBS results in low levels of urine sodium and chloride, whereas bartter syndrome has increased levels.³ The management involves dehydration correction.

PBS usually presents in the neonatal age group.⁴ Often, it presents before the typical manifestations of CF set in. In areas with low newborn screening, this metabolic feature coupled with failure to thrive can give a mammoth clue to physicians towards cystic fibrosis. This case report highlights the diagnostic dilemma that cystic fibrosis can be if its hallmark features have not yet presented.

Declaration of patient consent

The authors certify that they have obtained all appropriate patient consent.

Conflicts of interest

There are no conflicts of interest.

Ratnapriya Chowdhry¹, Rajwanti K Vaswani¹, Jane David¹

¹Department of Pediatrics, Seth GS Medical College, Mumbai, Maharashtra, India

Corresponding author: Ratnapriya Chowdhry, Department of Pediatrics, Seth GS Medical College, Mumbai, Maharashtra, India. E-mail: rchowdhry2794@gmail.com

References

- Alibakhshi R, Kianishirazi R, Cassiman J-J, Zamani M, Cuppens H. Analysis of the CFTR gene in iranian cystic fibrosis patients: Identification of eight novel mutations. J Cyst Fibros 2008;7:102– 9.
- Dahabreh MM, Najada AS. Pseudo-bartter syndrome, pattern and correlation with other cystic fibrosis features. Saudi J Kidney Dis Transpl 2013;24:292–6.
- Mantoo MR, Kabra M, Kabra SK. Cystic fibrosis presenting as pseudo-bartter syndrome: An important diagnosis that is missed! Indian J Pediatr 2020;87:726–32.
- Kintu B, Brightwell A. Episodic seasonal pseudo-bartter syndrome in cystic fibrosis. Paediatr Respir Rev 2014;15:19–21.

This is an open access journal, and articles are distributed under the terms of the Creative Commons Attribution-NonCommercial-ShareAlike 4.0 License, which allows others to remix, tweak, and build upon the work non-commercially, as long as appropriate credit is given and the new creations are licensed under the identical terms.

How to cite this article: Chowdhry R, Vaswani RK, David J. Hidden in Plain Sight—A Rare Presentation of Cystic Fibrosis with Pseudo-Bartter Syndrome. Indian J Nephrol. 2024;34:541. doi: 10.25259/ijn_53_23

Received: 12-01-2024; Accepted: 02-03-2024 Online First: 18-05-2024; Published: 30-08-2024 DOI: 10.25259/ijn_53_23

