Histological Spectrum of Hepatitis-Virus Associated Glomerulonephritis

Abstract

Background: Hepatitis virus-associated glomerulonephritis (HVGN) is a recognized extrahepatic manifestation of Hepatitis B virus (HBV) and Hepatitis C virus (HCV) infection. We report the prevalence and histological spectrum of HVGN in a tertiary care center in North India. Materials and Methods: The study was done on renal biopsies of patients showing serological evidence of HBV and/or HCV infection (2014-2022). Clinical data and viral serological markers were recorded. Renal biopsies were evaluated by light microscopy, immunofluorescence, and electron microscopy. Surface antigens in HBV-positive patients were detected using immunohistochemistry (IHC). Results: A total of 5179 native kidney biopsies were collected, of which 49 and 10 tested positive for HBV and HCV infection, respectively. IgA nephropathy (IgAN) (26.5%), followed by membranous nephropathy (16.3%), were the most common histological patterns in HBV-associated renal disease. The most common histologies were membranoproliferative glomerulonephritis (MPGN) pattern of injury (20%) and IgAN (20%). At the time of renal biopsy, liver function tests were deranged in 37% (n=18) and 40% of (n=4) HBV and HCV patients, respectively. IHC of no renal biopsies of patients with HBV infection were positive for HbsAg. Conclusion: IgAN is the most common glomerulonephritis (GN) associated with HBV infection and MPGN and IgAN were most commonly HCV-related GN.

Keywords: HBV, HCV, Hepatitis virus-associated glomerulonephritis, IgAN, Membranoproliferative glomerulonephritis, Renal biopsy

Introduction

Hepatitis virus-associated glomerulonephritis (HVGN) is a recognized extrahepatic manifestation of Hepatitis B (HBV) and C viral (HCV) infections.¹⁻³ Pathogenesis of HVGN includes immune complex-mediated injury, direct cytotoxic viral effects, and/or due to cryoglobulins.⁴ Glomerular disease can occur in 2.6-4.3% of patients with chronic HBV infection.5-8 The histological spectrum of HBV-associated GN commonly includes membranous nephropathy (MN), membranoproliferative glomerulonephriti (MPGN), IgA nephropathy (IgAN), and focal segmental glomerulosclerosis (FSGS).9 In HCV-associated GN, the glomerular pathology is commonly MPGN with or without Type 2 cryoglobulinemia, followed by MN, FSGS, and mesangioproliferative GN.³ Studies on hepatitis virus-associated renal disease are limited. The time between the detection of hepatitis via serology and the development of HVGN needs to be documented.

This is an open access journal, and articles are distributed under the terms of the Creative Commons Attribution-NonCommercial-ShareAlike 4.0 License, which allows others to remix, transform, and build upon the work non-commercially, as long as appropriate credit is given and the new creations are licensed under the identical terms.

The factors for the renal prognosis of HVGN are not well-documented. There are no reports on HVGN from Southeast Asia and the Indian subcontinent. We report the prevalence and histological spectrum of HVGN in a tertiary care center in North India.

Materials and Methods

The study included renal biopsies of patients with serological evidence of HBV and/or HCV infection over nine years (2014 to 2022) received in the Department of Pathology, SGPGIMS. Patients with HBsAg, HBV DNA, HCV antibody, and HCV RNA positive serology were included.

Clinical data and viral serology, namely HBsAg, HBeAg, HBe-Ab, HBV DNA, and HCV RNA levels were retrieved. Laboratory parameters, including autoimmune workup, urinalysis, seruigm biochemistry, and serum complement levels were noted from the records. The estimated glomerular filtration rate (eGFR) was calculated using

How to cite this article: Yadav R, Sengar P, Prasad N, Jain M, Prasad P, Agrawal V. Histological Spectrum of Hepatitis-Virus Associated Glomerulonephritis. Indian J Nephrol. doi: 10.25259/IJN_247_2024

Riti Yadav¹, Pratishtha Sengar^{1,2}, Narayan Prasad³, Manoj Jain¹, Pallavi Prasad¹, Vinita Agrawal¹

¹Department of Pathology, Sanjay Gandhi Postgraduate Institute of Medical Sciences, Lucknow, ²Department of Pathology, Institute of Medical Sciences, Banaras Hindu University, Varanasi, ³Department of Nephrology, Sanjay Gandhi Postgraduate Institute of Medical Sciences, Lucknow, India

Corresponding author: Vinita Agrawal, Department of Pathology, Sanjay Gandhi Postgraduate Institute of Medical Sciences, Lucknow, India. E-mail: vinita@sgpgi.ac.in; vinita.agrawal15@gmail.com

DOI: 10.25259/IJN_247_2024



Received: 22-05-2024 Accepted: 14-01-2025 Online First: 12-03-2025 Published: *** the chronic kidney disease epidemiology collaboration (CKD-EPI) creatinine equation. Oxford classification of IgA nephropathy criteria of tubular atrophy/interstitial fibrosis was used to assess the degree of tubulointerstitial injury.

All the biopsies were processed for light microscopy, immunofluorescence (IF), and electron microscopy using the standard protocol and stained with hematoxylin and eosin stain (H&E).

Sections of formalin-fixed paraffin-embedded (FFPE) renal tissue were analyzed by IHC using prediluted HbsAg (A10F1, Master Diagnostica, Spain). The staining was performed according to the manufacturer's instructions on a BenchMark-XT slide stainer (Ventana Medical Systems, Inc.). Liver biopsy tissue from an HBsAg-positive patient was used as a positive control. The Institute Ethics Committee approved the study (2024-151-IP-EXP-59) and patient consent was obtained.

Results

A total of 5179 native kidney biopsies were received between January 2014 and December 2022 in the department of pathology, SGPGIMS, Lucknow. HbsAg was positive in 49 patients; HBV DNA levels ranged from 20 to 406 million/IU. HCV antibody was positive in 10 patients, HCV RNA levels ranged from 1.64 to 3319 million/IU. The prevalence of HVGN was 1.1%, mostly due to HBV-related GN (0.95%), which constituted 83% of all HVGN.

Table 1 shows the demographic and clinical features of HBVand HCV-related GN. Transmission electron microscopy and evaluation were available for 21 biopsies. The findings were incorporated while analyzing the biopsies.

HBV-related renal disease

Of 49 patients, 12 were known to be HBsAg positive, and 37 were detected during workup for renal disease. In the former group, the duration from HBV infection to onset of renal disease was 8-168 (median-24) months [Table 1]; five patients (41%) were on antiviral therapy, and three were on remission. They also had a significantly (p=0.028) higher (33%) incidence of chronic liver disease (CLD) as compared to the newly diagnosed (6.8%).

Nephrotic-range proteinuria was observed in 27 patients (55%). Liver function tests were deranged in 18 (37%), of which 4 (8%) previously had HBV infection. One patient, positive for HBsAg, was co-infected with HIV. No significant clinical and histological features were associated with the presence of HBeAg.

IgAN (n=13; 26.5%) was the most common histological diagnosis [Figure 1a-b], followed by membranous nephropathy (n=8; 16.3%) [Figure 1c-e]. The other histological patterns included diffuse global glomerulosclerosis (DGGS) (n=8; 16.3%), minimal change disease (n=3; 6.1%), FSGS (n=3, 6.1%), amyloidosis (n=3; 6.1%), pauci-immune crescentic GN (n=3; 6.1%), and immune-complex mediated MPGN (n=2;

4%,). Tubulointerstitial pathology (acute tubular injury and tubulointerstitial nephritis) was noted in six (12%) biopsies. Histology for patients co-infected with HIV showed IgAN. Histology of five patients with CLD showed DGGS (n=2), MN (n=1), IgAN (n=1), and MPGN (n=1).

Most biopsies of IgAN showed segmental sclerosis (S1) (9/13) and mesangial hypercellularity (M1) (7/13). Only two biopsies showed endocapillary hypercellularity (E1), and one showed crescents (C1); significant tubular atrophy and interstitial fibrosis (T1-2 lesions) were present in six. In MN, one biopsy was PLA2R IHC positive, and three had raised serum anti-PLA2R levels. Two patients were not tested for serum PLA2R. IF did not show light chain restriction in all three amyloids and serum electrophoresis was negative for monoclonal proteins. Two patients had a history of long-standing tuberculosis, suggesting associated Serum Amyloid A (SAA).

IHC was performed in 40/49 biopsies, and none were positive for HBsAg expression [Figure 1f-g].

HCV-related renal disease

Workup for renal biopsy showed HCV infection in 7/10 patients. In already known HCV-positive patients (n=3), the onset of renal disease was after 18-84 months (median-36 months). Treatment with direct-acting antivirals sustained virologic response in all.

Half (50%) of patients had nephrotic-range proteinuria. Liver function test was deranged in 40% (n=4), of whom only one was previously known to be HCV-positive.

The most common histological patterns were MPGN [n=2; 20% (one immune-complex mediated and other C3GN with DN)] and IgA nephropathy (n=2; 20%). Other patterns were mesangioproliferative GN without IgA deposits (n=2; 20%; both had no immune deposits), DGGS (n=1; 10%), MCD (n=1; 10%), FSGS (n=1; 10%), and cryoglobulinemic GN (n=1; 10%) [Figure 1h].

Between patients with HCV- and HBV- associated renal disease, the former had significantly (p=0.030) higher liver enzymes. Patient demographics and laboratory parameters showed no significant difference between HBV- and HCV-associated GN [Table 1].

All patients received appropriate treatment including antiviral therapy. Steroids were deferred in all newly diagnosed patients with HBV or HCV infection to avoid a viral infection flare-up. Patients with FSGS and minimal change disease were given antiviral therapy to which steroids were eventually added.

For 27 patients with HVGN, the follow up duration was 6 -36 months (median- 20 months). Follow-up was available in 22/49 patients with HBV-associated renal disease. Of the six IgAN patients, half and half showed complete and partial remission, one of which was also HIV positive. All three patients with FSGS had a partial response. The two

Table 1: Clinicopathological features in HBV and HCV-related glomerulonephritis

Parameters	HBV-related GN (n=49)	HCV-related GN (n=10)	p-value
Demographic variables			
Age, years	$\textbf{35.7} \pm \textbf{15.7}$	$\textbf{38.2}\pm\textbf{12}$	0.637
Gender (M/F)	36/13 (73.5% vs 26.5%)	7/3 (70% vs 30 %)	0.822
Hypertension, n (%)	24 (49%)	4 (40%)	0.604
Diabetes mellitus, n (%)	3 (6%)	2 (20 %)	0.151
Chronic liver disease, n (%)	5 (10%)	3 (30%)	0.217
Biochemical parameters			
Serum creatinine (mg/dL)	$\textbf{3.06} \pm \textbf{2.7}$	1.9 ± 1.7	0.231
Proteinuria (g/day)	$\textbf{3.8}\pm\textbf{2.6}$	4.3 ± 5	0.359
Serum protein (g/dL)	$\textbf{5.9} \pm \textbf{1.1}$	6.7 ± 1.5	0.108
Serum albumin (g/dL)	3 ± 0.9	$\textbf{3.3}\pm\textbf{0.67}$	0.370
Proteinuria, n (%)	43 (87.8 %)	9 (90 %)	0.841
Hematuria, n (%)	28 (57%)	8 (80%)	0.176
Serum C3, mg/dL	$\textbf{100.9} \pm \textbf{33.2}$	119.5 ± 59.5	0.191
Serum C4, mg/dL	$\textbf{37.4} \pm \textbf{17.2}$	$\textbf{31.3} \pm \textbf{14.7}$	0.501
SGOT, IU/L	47.8 ± 10	$\textbf{75.9} \pm \textbf{7.9}$	0.165
SGPT, IU/L	40.2 ± 7.2	$\textbf{97.9} \pm \textbf{64.9}$	0.030*
ALP, IU/L	154.7 ± 10.3	$\textbf{137.9} \pm \textbf{24.6}$	0.669
eGFR (mL/min/1.73 m ²)	53 ± 45.7	67.9 ± 43.2	0.348
CKD I/II, n (%)	15 (30.6 %)	6 (60%)	0.076
CKD III-V, n (%)	34 (69.4 %)	4 (40%)	
Histological features			
IgA Nephropathy, n (%)	13 (26.5%)	2 (20 %)	0.665
MN, n (%)	8 (16.3%)	0	0.169
DGGS, n (%)	8 (16.3 %)	1 (10 %)	0.612
MCD, n (%)	3 (6.1 %)	1 (10 %)	0.656
FSGS, n (%)	3 (6.1 %)	1 (10 %)	0.656
MPGN, n (%)	2(4 %)	2 (20 %)	0.068
Amyloidosis, n (%)	3 (6.1 %)	0	0.421
Pauci-immune crescentic GN, n (%)	3 (6.1 %)	0	0.421
Mesangioproliferative GN, n (%)	0	2 (20 %)	0.002*
Cryoglobulinemic GN, n (%)	0	1 (10%)	0.395
ATN, CTIN, or TIN, n (%)	6 (12 %)	0	0.243
Overall			0.361
Tubular and interstitial injury scores (as per MEST cla	assification)		
0, n (%)	30 (61 %)	7 (70 %)	0.319
1, n (%)	10 (21 %)	3 (30 %)	
2, n (%)	9 (18 %)	0	

ALP: Alkaline phosphatase, ATN: Acute tubular necrosis, CKD: Chronic kidney disease, CTIN: Chronic tubulointerstitial nephritis, DGGS: Diffuse global glomerulosclerosis, eGFR: Estimated glomerular filtration rate, FSGS: Focal segmental glomerulosclerosis, GN: Glomerulonephritis, MN: Membranous nephropathy, MPGN: Membranoproliferative glomerulonephritis, MCD: Minimal change disease, TIN: Tubulointerstitial nephritis, SGOT: Serum glutamic oxaloacetic transaminase, SGPT: Serum glutamate pyruvate transaminase, HBV: Hepatitis B virus, HCV: Hepatitis C virus, MEST: Oxford classification for IgAN-Mesangial proliferation, Endocapillary proliferation, Segmental sclerosis, Tubular atrophy. *significant P value.

patients with membranous nephropathy showed partial to complete response. All patients with pauci-immune crescentic GN (n=3), DGGS (n=5), amyloidosis, MPGN, and tubulointerstitial nephritis remained dialysis-dependent.

Follow-up was available in 5/10 patients with HCVassociated renal disease. Both patients with IgAN showed remission. However, one patient, each of FSGS and MCD, showed no response to therapy. The patient with DGGS remained dialysis dependent. The latter was recently detected with multiple myeloma and was on a bortezomib, cyclophosphamide and dexamethasone (VCD) regimen (with a difference of 7 years from diagnosis to need of renal biopsy).

Discussion

The prevalences of HBV and HCV infection in India are 0.87-21.4% and 0.19- 53.7%, respectively.¹⁰ The data on hepatitis virus-associated renal disease from India and Southeast Asia are limited. We studied the prevalence and clinicopathological characteristics of HBV and HCV-

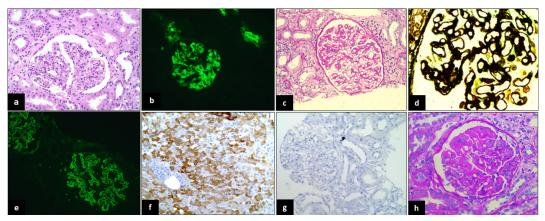

Figure 1: IgA nephropathy: (a) Glomerulus shows diffuse mesangial hypercellularity (H&E,400x); (b) 3+ glomerular mesangial immune deposit (IF,400x). Membranous nephropathy (MN): (c) Glomerulus is enlarged with thickened and stiff capillary loops (PAS,400x); (d) Glomerulus showing subepithelial argyrophilic spikes (PASM, 400x); (e) 3+ fine granular subepithelial immune deposits (IF, 400x). Cryoglobulinemic glomerulonephritis: (f) Glomerulus shows fuchsinophilic subendothelial deposits and intra-capillary hyaline thrombi (MT,400X). (g) Positive control of Hepatitis B-virus (HBV) surface antigen IHC in a case of HBV positive liver biopsy (IHC,400x); (h) A case of MN negative for immunohistochemistry (IHC,400x).

associated renal disease over nine years in a tertiary care Institute in North India.

We observed a 1.1% prevalance of HVGN, primarily due to HBV-related GN (0.95%), which is much lower than other Asian countries, like China, where it has been reported as 2.6-4.3%.⁵⁻⁸

The pathogenesis of hepatitis-associated GN involves the deposition of in-situ or circulating immune complexes, virus-induced immunological effector mechanisms, or direct cytotoxic glomerular or tubular injury.¹¹ The size, charge, and molecular weights of hepatitis antigens determine their pathogenicity and location of immune deposits.¹² Formed HBeAg antigen-antibody immune complexes are cationic and small and tend to deposit in the subepithelial region. In contrast, HBsAg or HBcAg-antibody complexes are anionic and large and restricted to the mesangial and subendothelial regions.² Renal tubular epithelial cells have been known to express HBsAg and HBcAg.¹³ Studies show that serum from patients of chronic hepatitis B promotes apoptosis of renal tubular cells by upregulating the Fas-signaling pathway.¹⁴

In our study, IgAN and concomitant MPGN and IgAN were the most common renal manifestations of HBV and HCV-associated renal diseases, respectively. The higher prevalence of IgAN could be related to liver dysfunction in these patients. In contrast, Kong *et al.*¹⁵ and Chen *et al.*¹⁶ reported MN as the most common GN. However, Zhang *et al.*¹⁷ reported mesangioproliferative GN as the most common type. HBV infection was identified as an independent risk factor for CKD in rural China.¹⁸

Kong *et al.*, studied 500 renal biopsies and detected HBsAg and HbcAg by IHC in only three (0.6%) and six (1.2%) of them, respectively.¹⁵ IHC of all biopsies in our study

were negative for HBsAg, despite a positive control in each staining batch. This may be because we performed IHC on FFPE tissue, while many of the previous studies demonstrated immune staining on frozen tissue.^{15,17} Similar results were observed by Nikolopoulou A *et al.* when they evaluated the staining in six renal biopsies.¹⁹ Zhang Y *et al.* detected HBsAg in all ten biopsies with acute post-infectious HBV GN.²⁰ Chen *et al.* and Zhang *et al.* demonstrated HBsAg in 76.2% and 41.3% of renal biopsies, respectively.^{16,17} Table 2 shows the summary of various studies evaluating IHC for HBsAg in renal biopsies of positive patients. Prospective studies utilizing more sensitive methods on fresh renal tissue in known HBV/HCV patients are required to understand the pathogenesis of HV-associated renal disease.

On follow-up, 15% of our patients developed end-stage renal disease, requiring renal transplant. There are studies on the effect of HBV infection in renal transplant recipients. HBsAg-positive kidney transplant recipients face a 2.5- and 1.5-fold higher mortality risk and risk of allograft loss, respectively.²¹ There was 80% graft survival after 6 months of transplantation in HCV-positive renal transplant recipients compared to 91% in HCV-negative patients (p < 0.001).²² Mo *et al.* found significant differences in survival between positive and negative HBsAg patients and those receiving antiviral therapy (p = 0.020). The study concluded that lifelong antiviral therapy is essential, and patients with high preoperative HBV titers should be closely monitored for reactivation.²³

The European Association for the Study of the Liver (EASL) guidelines suggest that combined liver and kidney transplantation should be considered in cirrhotic patients with renal disease.²⁴ Direct-acting antiviral therapy has

Study	Detection Method (IHC, paraffin/frozen)	HBsAg	HBcAg
Chen L et al. ¹⁶	IHC (paraffin section)	76.2% (48/63)	42.9% (27/63)
Zhang L <i>et al.</i> 17	IHC (frozen section)	41.3% (136/329)	43.5 % (143/329)
Kong D et al. ¹⁵	IHC (frozen section)	0.6% (3/500)	1.2% (6/500)
Zhang Y et al. ²⁰	Immunoperoxidase (paraffin section) Only in HBV-PIGN	100% (10/10)	Not done
Nikolopoulou A et al. ¹⁹	IHC (paraffin) only in HBV MN	Not detected (0/6)	Not done
Present study	IHC (paraffin section)	Not detected (0/40)	Not done

HBV: Hepatitis B virus, IHC: Immunohistochemistry, HBsAg: Hepatitis B surface antigen, HBcAg: Hepatitis B core-antigen, PIGN: Postinfectious glomerulonephritis, MN: Membranous nephropathy, GN: Glomerulonephritis.

significantly improved outcomes in HCV-positive renal transplant recipients.²⁵ Therefore, studies are needed to determine if patients with hepatitis C can undergo kidney transplants with acceptable long-term outcomes.

In conclusion, we present our study of HBV and HCVrelated renal disease, with a focus on HBV. IgAN was the most common GN associated with HBV infection, while MPGN, both immune-complex mediated and C3GN, and IgAN were most common in HCV-related GN. We suggest routine screening of all patients with renal disease for hepatitis infection.

Conflicts of interest: There are no conflicts of interest.

References

- 1. Ayodele OE, Salako BL, Kadiri S, Arije A, Alebiosu CO. Hepatitis B virus infection: Implications in chronic kidney disease, dialysis and transplantation. Afr J Med Med Sci 2006;35:111-9.
- Bhimma R, Coovadia HM, Adhikari M. Hepatitis B virusassociated nephropathy in black South African children. Pediatr Nephrol 1998;12:479-84.
- D', Amico G. Renal involvement in hepatitis C infection: Cryoglobulinemic glomerulonephritis. Kidney Int 1998;54:650-71.
- 4. Gupta A, Quigg RJ. Glomerular diseases Associated with hepatitis B and C. Adv Chronic Kidney Dis 2015;22:343-51.
- Hu R, Quan S, Wang Y, Zhou Y, Zhang Y, Liu L, *et al*. Spectrum of biopsy proven renal diseases in Central China: A 10year retrospective study based on 34,630 cases. Sci Rep 2020;10:10994.
- Zhang X, Liu S, Tang L, Wu J, Chen P, Yin Z, *et al*. Analysis of pathological data of renal biopsy at one single center in China from 1987 to 2012. Chin Med J (Engl) 2014;127:1715-20.
- Yang Y, Zhang Z, Zhuo L, Chen DP, Li WG. The spectrum of biopsy-proven glomerular disease in China: A systematic review. Chin Med J (Engl) 2018;131:731-5.
- Nie P, Chen R, Luo M, Dong C, Chen L, Liu J, et al. Clinical and pathological analysis of 4910 patients who received renal biopsies at a single center in Northeast China. Biomed Res Int 2019;2019:6869179.
- 9. Kupin WL. Viral-associated GN: Hepatitis B and other viral infections. Clin J Am Soc Nephrol 2017;12:1529-33.
- Kumar D, Peter RM, Joseph A, Kosalram K, Kaur H. Prevalence of viral hepatitis infection in India: A systematic review and metaanalysis. J Educ Health Promot 2023;12:103.
- Diao Z, Ding J, Yin C, Wang L, Liu W. Purified hepatitis B virus induces human mesangial cell proliferation and extracellular matrix expression in vitro. Virol J 2013;10:300.

- Li L, Li LS, Chen HP, Zhou HZ, Ji DX, Tang Z, et al. Primary glomerulonephritis in China. Analysis of 1001 cases. Chin Med J (Engl) 1989;102:159-64.
- Ren J, Wang L, Chen Z, Ma ZM, Zhu HG, Yang DL, et al. Gene expression profile of transgenic mouse kidney reveals pathogenesis of hepatitis B virus associated nephropathy. J Med Virol 2006;78:551-60.
- Deng CL, Song XW, Liang HJ, Feng C, Sheng YJ, Wang MY. Chronic hepatitis B serum promotes apoptotic damage in human renal tubular cells. World J Gastroenterol 2006;12:1752-6.
- 15. Kong D, Wu D, Wang T, Li T, Xu S, Chen F, *et al.* Detection of viral antigens in renal tissue of glomerulonephritis patients without serological evidence of hepatitis B virus and hepatitis C virus infection. Int J Infect Dis 2013;17:e535-8.
- Chen L, Wu C, Fan X, Gao J, Yin H, Wang T, *et al*. Replication and infectivity of hepatitis B virus in HBV-related glomerulonephritis. Int J Infect Dis 2009;13:394-8.
- Zhang L, Meng H, Han X, Han C, Sun C, Ye F, *et al*. The relationship between HBV serum markers and the clinicopathological characteristics of hepatitis B virus-associated glomerulonephritis (HBV-GN) in the northeastern Chinese population. Virol J 2012;9:200.
- Du Y, Zhang S, Hu M, Wang Q, Liu N, Shen H, et al. Association between hepatitis B virus infection and chronic kidney disease: A cross-sectional study from 3 million population aged 20 to 49 years in rural China. Medicine (Baltimore) 2019;98:e14262.
- 19. Nikolopoulou A, Teixeira C, Cook HT, Roufosse C, Cairns THD, Levy JB, *et al*. Membranous nephropathy associated with viral infection. Clin Kidney J 2020;14:876-83.
- Zhang Y, Li J, Peng W, Yu G, Wang L, Chen J, *et al*. HBV-Associated postinfectious acute glomerulonephritis: A report of 10 cases. PLoS One 2016;11:e0160626.
- Thongprayoon C, Kaewput W, Sharma K, Wijarnpreecha K, Leeaphorn N, Ungprasert P, et al. Outcomes of kidney transplantation in patients with hepatitis B virus infection: A systematic review and meta-analysis. World J Hepatol 2018;10:337-46.
- 22. Ridruejo E, Díaz C, Michel MD, Soler Pujol G, Martínez A, Marciano S, *et al.* Short and long term outcome of kidney transplanted patients with chronic viral hepatitis B and C. Ann Hepatol 2010;9:271-7.
- Mo H, Min S, Han A, Jung IM, Ha J. Outcome after kidney transplantation in hepatitis B surface antigen-positive patients. Sci Rep 2021;11:11744.
- Van Wagner LB, Baker T, Ahya SN, Norvell JP, Wang E, Levitsky J. Outcomes of patients with hepatitis C undergoing simultaneous liver-kidney transplantation. J Hepatol 2009;51:874-80.
- Shah NJ, Russo MW. Is it time to rethink combined liver-kidney transplant in hepatitis C patients with advanced fibrosis? World J Hepatol 2017;9:288-92.