#### Corresponding author:

per 1000 cases as a cause of hypertension.<sup>3</sup> The exact pathophysiology is unknown, but radiation causes cell cycle arrest and ROS-induced DNA damage to rapidly proliferating endothelium,<sup>4</sup> induces the release of Thromboxane, Von Willebrand factor, and platelet adhesion predisposing arterial thrombosis.<sup>5</sup> Increased pro-inflammatory to cytokines such as interleukin-1, IL-6, TNF-a, and TGF-b induce the transformation of fibroblast to matrix-producing myofibroblast, leading to connective tissue proliferation, periarterial fibrosis, and accelerated atheroma formation.<sup>6</sup> The aorta, proximal segment, and renal artery ostium are involved due to increased shear stress or irradiation of lymphnodes in proximity to the renal hilum. Treatment is either percutaneous intervention, bypass surgery, or nephrectomy. Our patient had no other risk factors for atherosclerosis. Endovascular procedure was chosen as it has lower perioperative morbidity and shorter hospital stay. Long-term patency is better with surgical repair with the added risk of surgical challenge due to distorted anatomy in prior field of irradiation.

We suggest that patients who develop hypertension after abdominal radiation should be evaluated for RAS, and PTCA with stenting is effective.

**Declaration of patient consent:** The authors certify that they have obtained all appropriate patient consent.

Conflicts of interest: There are no conflicts of interest.

## Kosha Patel<sup>1</sup>, Sishir Gang<sup>1</sup>, Umapati Hegde<sup>1</sup>, Abhijit Konnur<sup>1</sup>, Hardik Patel<sup>1</sup>

<sup>1</sup>Department of Nephrology, Muljibhai Patel Urological Hospital, Nadiad, Gujarat, India Kosha Patel, Department of Nephrology, Muljibhai Patel Urological Hospital, Nadiad, Gujarat, India. E-mail: kosha1012d@gmail.com

## References

- 1. Thun MJ, DeLancey JO, Ward EM. The global burden of cancer: Priorities for prevention. Carcinogenesis 2010;31:100-10.
- Shapiro AP, Cavallo T, Cooper W, Lapenas D, Bron K, Berg G. Hypertension in radiation nephritis. Report of a patient with unilateral disease, elevated renin activity levels, and reversal after unilateral nephrectomy. Arch Intern Med 1977;137:848-51.
- Bali L, Silhol F, Kateb A, Vaisse B. [Renal artery stenosis after abdominal radiotherapy]. Ann Cardiol Angeiol (Paris) 2009;58:183-6.
- Lee MO, Song SH, Jung S, Hur S, Asahara T, Kim H, et al. Effect of ionizing radiation induced damage of endothelial progenitor cells in vascular regeneration. Arterioscler Thromb Vasc Biol 2012;32:343-52.
- 5. Verheij M, Dewit LG, Boomgaard MN. Ionizing radiation enhances platelet adhesion to the extracellular matrix of human endothelial cells by an increase in the release of von Willebrand factor. Radiat Res 1994;137:202-7.
- 6. Asscher AW, Wilson C, Anson SG. Sensitisation of blood vessels to hypertensive damage by x-irradiation. Lancet 1961;1:580-3

This is an open access journal, and articles are distributed under the terms of the Creative Commons Attribution-NonCommercial-ShareAlike 4.0 License, which allows others to remix, transform, and build upon the work non-commercially, as long as appropriate credit is given and the new creations are licensed under the identical terms.

How to cite this article: Patel K, Gang S, Hegde U, Konnur A, Patel H. Radiation-Induced Renal Artery Stenosis. Indian J Nephrol. 2025;35:296-8. doi: 10.25259/ijn\_485\_23

Received: 31-10-2023; Accepted: 13-11-2023; Online First: 22-05-2024; Published: 25-02-2025

DOI: 10.25259/ijn\_485\_23



# Zebra Bodies in the Kidney: Is it a Pathognomonic Finding of Fabry Disease?

## Abstract

Zebra bodies are intralysosomal lamellar inclusion bodies. It is accepted as a specific feature of Fabry disease. However, it has been reported in many hereditary and acquired conditions. We are reporting Zebra bodies in the kidneys of cases with Rheumatoid Arthritis and hydroxychloroquine-induced phospholipidosis. Case 1: A 55-year-old male presented with hypertension and renal dysfunction. Serum ANA and anti-CCP antibodies were positive. A kidney biopsy revealed chronic tubulointerstitial nephritis with Zebra Bodies in the podocytes. Genetic analysis was negative for Fabry disease. Case 2: A 34-year-old female with Systemic Lupus Erythematosus on Hydroxychloroquine for a year presented with subnephrotic proteinuria. Serum ANA and anti-dsDNA antibodies were positive. Electron microscopy showed lamellated osmiophilic inclusion bodies in the tubular and visceral epithelial cells. Thus, Zebra bodies are not pathognomonic for Fabry disease and Rheumatoid Arthritis should also be considered in the differential diagnosis, particularly if family or drug history is negative.

Keywords: Drug-induced phospholipidosis, Fabry disease, Hydroxychloroquine, Rheumatoid arthritis, Zebra bodies

### Introduction

Zebra bodies are widely accepted as a specific Fabry disease (FD) feature.<sup>1</sup> However, zebra bodies are also

reported in many hereditary diseases and drug-induced phospholipidosis.<sup>2–5</sup> Here we describe zebra bodies in the kidneys of cases with rheumatoid arthritis and systemic lupus erythematosus.

## **Case Reports**

#### Case 1

A 55-year-old male presented with hypertension and renal dysfunction for 3 months. He gave a history of pain in the small joints of both hands and wrists, associated with prolonged morning stiffness for 6 months. Joint pain was additive in nature. He did not give a history of fever, weight loss, pain in other joints, hematuria, or oliguria. He has never been evaluated and treated for joint pain. His blood pressure was 160/100 mmHg. Clinical examinations were unremarkable except for pallor, swelling, and tenderness of the proximal and distal interphalangeal joint. Laboratory values are mentioned in Table 1. Urine had bland sediments, and 24-h urine protein was 900 mg. Serum antinuclear antibody (ANA-30 U/mL) and anti-CCP antibodies (304.6 U/ mL) were positive. Kidney biopsy revealed non-proliferative glomeruli, focal chronic tubulointerstitial nephritis, and interstitial fibrosis and tubular atrophy of 30%-35% of the sampled cortex. Direct immunofluorescence was negative. Electron microscopy showed enlarged visceral epithelial cells containing many osmophilic lamellated/ whorl-like structures in the cytoplasm (zebra bodies) and focal foot process effacement. [Figure 1a-c] Genetic analysis (next-generation sequencing) was negative for FD. He is being treated with antihypertensive (telmisartan + hydrochlorothiazide), sodium bicarbonate, and antirheumatoid treatment (3 weeks tapering dose prednisolone along with sulfasalazine). Presently, arthritis is in remission and renal function is stable.

#### Case 2

A 34-year-old female housewife with systemic lupus erythematosus on hydroxychloroquine for 1 year presented with subnephrotic proteinuria. Clinical examination was unremarkable. Laboratory values are mentioned in Table 1. Urine had bland sediments, and 24-h urine Protein was 1500 mg. Serum antinuclear antibody (ANA- 60 U/

# Table 1: Baseline characteristics and kidney histology of the cases

Parameters (Normal value)	Case 1	Case 2
Total leucocyte count (mm <sup>3</sup> )	6700	56,000
Red blood cell count (mm <sup>3</sup> )	283,000	313,000
Platelet count (10 <sup>3</sup> /mm <sup>3</sup> )	177	184
Hemoglobin (g/dL)	10.70	11.80
ESR (mm/h)	55	22
Serum creatinine (mg/dL)	2.11	1.89
Blood urea nitrogen (mg/dL)	52	28
Serum sodium (mMol/L)	129	137
Serum potassium (mMol/L)	5.4	3.8
Serum uric acid (mg/dL)	6.4	6.8
Serum Ca <sup>2+</sup> (mg/dL)	8.8	9.2
Serum phosphate (mg/dL)	4.3	3.5
Serum total bilirubin (mg/dL)	1.3	0.9
ALP (U/L)	126	67
SGPT (IU/L)	25	33
SGOT (IU/L)	81	28
Total serum protein (g/dL)	6.8	7.2
Serum albumin (g/dL)	4.0	3.4
RBS (mg/dL)	118	123
HIV/HbSAg/HCV	Nonreactive	Nonreactive
ANA	Positive	Positive
Anti-dsDNA antibodies	Negative	Positive
Anti-CCP antibodies	Positive	Negative
ANA, PR3 and MPO ANCA	Negative	Negative
Complement C3 (mg/dL)	108	96
Complement C4 (mg/dL)	18.1	22
USG KUB	Bilateral normal-sized kidney	Bilateral normal-sized kidney
Kidney histology	Chronic tubulointerstitial nephritis with the presence of zebra bodies in podocytes with focal podocyte effacement.	Lamellated osmiophilic inclusion bodies in the tubular epithelial and visceral epithelial cell cytoplasm with focal podocyte effacement.

ESR: Erythrocyte sedimentation rate, ALP: Alkaline phosphatase, SGPT: Serum glutamic pyruvic transaminase, SGOT: Serum glutamic-oxaloacetic transaminase, RBS: Random blood sugar, HIV: Human immunodeficiency virus, HbSAg: Hepatitis B surface antigen, HCV: Hepatitis C virus, ANA: Antinuclear antibody, MPO ANCA: Myeloperoxidase Antineutrophil cytoplasmic antibody, PR3 ANCA: Proteinase 3 Antineutrophil cytoplasmic antibody, USG KUB: Ultrasound of the kidneys, ureters, and bladder, Anti-CCP: Anti-cyclic citrullinated peptide

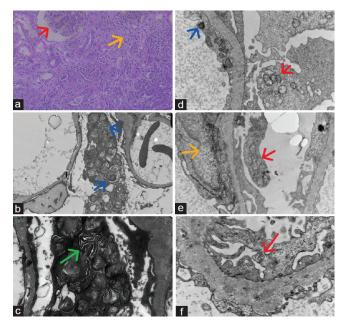

Figure 1: Kidney biopsy of Case 1: (a) Shows non-proliferative glomeruli (red arrow), focal chronic tubulointerstitial nephritis (yellow arrow), and interstitial fibrosis and tubular atrophy of cortex (40×, PAS, light microscopy), (b) Show enlarged visceral epithelial cells containing many osmophilic lamellated/whorl-like structures (zebra bodies) in the cytoplasm (blue arrows) and focal foot process effacement on low magnification (1500× electron microscopy), (c) Show osmophilic lamellated/whorl-like structures (zebra bodies) in the cytoplasm of enlarged visceral epithelial cells (green arrow) and focal foot process effacement on high magnification (4000× electron microscopy), and Case 2: Electron microscopy shows (d) electron-dense deposits (blue arrow), and osmophilic lamellated/ whorl-like structures (zebra bodies) in the cytoplasm of visceral epithelial cells (red arrow) (5000×), (e) tubuloreticular inclusions (yellow arrow) in endothelial cells, and osmophilic lamellated/ whorl-like structures (zebra bodies) in the cytoplasm of visceral epithelial cells (red arrow) (5000×), (f) some osmophilic lamellated/ whorl-like structures (zebra bodies) in the cytoplasm of visceral epithelial cells (red arrow) (8000×). PAS: Periodic acid-Schiff.

mL) and anti-dsDNA antibodies (340 IU/mL) were positive. Serum complement levels were normal. Kidney biopsy revealed non-proliferative glomeruli without evidence of tuft necrosis, capillary wall thickening, tuft sclerosis, and subendothelial immune complex deposit. IFTA involved 8%–10% sampled cortex. Direct immunofluorescence was negative. EM showed several tubuloreticular inclusions in endothelial cells; a osmophilic lamellated/whorl-like structures in the cytoplasm of endothelial, visceral, and tubular epithelial cells; and focal foot process effacement. [Figure 1d-f] She has been advised prednisolone (0.5 mg/ kg), ramipril 5 mg daily, and hydroxychloroquine.

### Discussion

We describe two cases with rheumatological conditions whose kidney biopsies showed showed lamellar inclusion bodies indicative of lipid deposit. The first one was probably due to rheumatoid arthritis, and the second presumably hydroxychloroquine-induced was renal phospholipidosis. Lamellar inclusion (zebra bodies) in the kidney is widely believed as a pathognomonic for FD. However, mimics of zebra bodies have been seen in many hereditary diseases such as FD, Nail-Patellalike renal disease (NPLRD), and Niemann-Pick disease, as well as in acquired conditions such as drug-induced kidney phospholipidosis and silicon nephropathy.<sup>2,4,5</sup> FD is characterized by a deficiency of the alpha-galactosidase-A enzyme.<sup>1,3</sup> The lack of systemic manifestation of FD and negative genetic analysis in our first case led to the unlikelihood of FD. Due to the unavailability of tests in the institute laboratory, we did not estimate the serum or leucocyte alpha-galactosidase A level. Thus, the diagnosis of FD in the first case was excluded.

The typical histological finding in NPLRD is the curvilinear deposition of type-III collagen fibrils. Other changes include minimal-change disease, focal segmental glomerulosclerosis, foot process effacement, and normal EM.<sup>2</sup> The absence of dysplastic nails and patella and typical basement membrane changes in the kidney of both cases excluded the possibility of LMX1B-associated nephropathy.

Drug-induced phospholipidosis refers to the intracellular lysosomal accumulation of phospholipids in the form of lamellar bodies.<sup>4</sup> Because drug-induced phospholipidosis and FD have similar light and electron microscopic features, a diagnostic dilemma may arise, especially when the drug history is unavailable. Thus, in our second case, the history of the hydroxychloroquine treatment together with the absence of clinical manifestations and negative genetic analysis of FD established the diagnosis of hydroxychloroquine-induced renal phospholipidosis.

It is difficult to distinguish the lamellar body morphologically based on the renal cells involved and ultrastructure characteristics.<sup>6</sup> The curvilinear inclusion bodies are highly suggestive of drug-induced phospholipidosis, but it does not seem to be uniform findings.<sup>6</sup> Similarly, in agreement, we also did not find curvilinear bodies in either patient. These ultrastructure characteristics could be only a clue for differential diagnosis but not confirmatory features. Thus, detailed information on clinical manifestation, drug history, and genetic workup is required to establish the diagnosis. We speculate that the presence of zebra bodies in the first case was a manifestation of autoimmune activity.

Zebra bodies are non-pathognomonic. Only histological features would not help in the diagnosis. Detailed information on clinical manifestation, drug history, and genetic workup is required to establish the diagnosis. Rheumatoid arthritis should also be considered in the

differential diagnosis, particularly if family or drug history is negative.

#### Acknowledgment

We are thankful to Dr. Alok Sharma, MD, Technical Director of Renal Pathology and Transmission Electron Microscopy, Dr. Lal Path Labs Ltd, for providing histopathology images of the patient.

**Declaration of patient consent:** The authors certify that they have obtained all appropriate patient consent.

Conflicts of interest: There are no conflicts of interest.

## Prem S. Patel<sup>1</sup>, Prit P. Singh<sup>1</sup>, Amresh Krishna<sup>1</sup>, Om Kumar<sup>1</sup>, Archana<sup>2</sup>

<sup>1</sup>Department of Nephrology, Indira Gandhi Institute of Medical Science, <sup>2</sup>Department of Microbiology, All India Institute of Medical Sciences, Patna, Bihar, India

#### Corresponding author:

Prem S. Patel, Department of Nephrology, Indira Gandhi Institute of Medical Science, Patna - 800 014, Bihar, India. E-mail: drpspdm@gmail.com

## References

1. Huang X, Zhang R. Zebra bodies in the kidney. N Engl J Med 2020;383:e2. doi: 10.1056/NEJMicm1912889.

- Lei L, Oh G, Sutherland S, Abra G, Higgins J, Sibley R, et al. Myelin bodies in LMX1B-associated nephropathy: Potential for misdiagnosis. Pediatr Nephrol 2020;35:1647-57.
- 3. de Menezes Neves PDM, Machado JR, Custódio FB, Dos Reis Monteiro MLG, Iwamoto S, Freire M, *et al*. Ultrastructural deposits appearing as "Zebra Bodies" in renal biopsy: fabry disease? - comparative Case Reports. BMC Nephrol 2017;18:157. doi: 10.1186/s12882-017-0571-0.
- Manabe S, Mochizuki T, Sato M, Kataoka H, Taneda S, Honda K, et al. Lupus nephritis and hydroxychloroquine-associated zebra bodies: not just in fabry disease. Kidney Med 2021;3:442-446.
- 5. Grafft CA, Fervenza FC, Semret MH, Orloff S, Sethi S. Renal involvement in neimann-pick disease. NDT Plus 2009;2:448-51.
- Sakuraba H, Tsukimura T, Tanaka T, Togawa T, Takahashi N, Mikami D, et al. Clinical and biochemical investigation of male patients exhibiting membranous cytoplasmic bodies in biopsied kidney tissues; a pitfall in diagnosis of fabry disease. J Nephropathol 2015;4:91-6.

This is an open access journal, and articles are distributed under the terms of the Creative Commons Attribution-NonCommercial-ShareAlike 4.0 License, which allows others to remix, transform, and build upon the work non-commercially, as long as appropriate credit is given and the new creations are licensed under the identical terms.

How to cite this article: Patel PS, Singh PP, Krishna A, Kumar O, Archana. Zebra Bodies in the Kidney: Is it a Pathognomonic Finding of Fabry Disease? Indian J Nephrol. 2025;35:298-301. doi: 10.25259/ijn\_392\_23

Received: 07-09-2023; Accepted: 02-11-2023; Online First: 04-06-2024; Published: 25-02-2025

DOI: 10.25259/ijn\_392\_23



# Anti-Phospholipase A2 Receptor Antibody Testing to the Rescue

### Abstract

Serological testing for M-type anti-phospholipase A2 receptor antibodies (antiPLA2R Ab) has abrogated the need for kidney biopsy to diagnose membranous nephropathy in the appropriate clinical setting. We report a case of a 63-yearold hypertensive male who presented with nephrotic syndrome associated with autosomal dominant polycystic kidney disease which was effectively diagnosed with the use of antiPLA2R Ab test. He achieved complete remission upon treatment with Rituximab. Hitherto, all anecdotal case reports of this uncommon association were diagnosed only by kidney biopsy. We highlight the usefulness of PLA2RAb especially in such cases of difficult-to-biopsy kidneys.

Keywords: Membranous nephropathy, Nephrotic syndrome, PLA2R, Polycystic kidneys, Rituximab

## Introduction

Serological testing for M-type antiphospholipase A2 receptor antibodies (antiPLA2R Ab) has abrogated the need for kidney biopsy to diagnose membranous nephropathy in appropriate clinical settings.<sup>1</sup> The use of enzyme-linked immunosorbent assay testing for antiPLA2R Ab to diagnose and monitor response to treatment has been endorsed in the 2021 guideline by the Kidney Diseases Improving Global Outcomes.<sup>2</sup> We report a case of nephrotic syndrome associated with autosomal dominant polycystic kidney disease, which was effectively diagnosed and managed using an antiPLA2R Ab test.

## **Case Report**

A 63-year-old man with a history of well-controlled hypertension for the past 5 years presented to the Nephrology services of our hospital with complaints of progressive pedal edema over 1 month. There were no other symptoms. On examination, the patient had bilateral pedal edema and blood pressure was 130/80 mmHg. The rest of the systemic examination was normal except for a ballotable kidney on the left side.

Investigations showed Hemoglobin of 14.2 g/dL, serum creatinine of 1.2 mg/dL, HbA1c 5.9%, fasting total