A Novel Mutation in *GATA3* Gene in a Case of Hypoparathyroidism, Deafness, and Renal Dysplasia Syndrome

Abstract

A 39-year-old male was incidentally detected to have hypertension and chronic kidney disease (CKD) with left solitary functioning kidney in 2017. He has bilateral sensorineural hearing loss since adolescence. He was initially suspected to have adynamic bone disease in view of low parathyroid hormone levels and was started on teriparatide injections and calcium supplements. Despite all these measures, he had persistent hypocalcemia and low parathyroid hormone levels. Hence, Hypoparathyroidism, Deafness, and Renal dysplasia (HDR) syndrome was suspected, and the patient was evaluated for the same. Genetic analysis revealed the presence of a *de novo* and a novel frameshift mutation in GATA-binding protein 3 (*GATA3*) gene on chromosome 10p. To the best of our knowledge, this is the first case report of HDR syndrome being diagnosed by genetic analysis in India

Keywords: Adynamic Bone Disease, deafness and kidney, GATA3 gene, HDR syndrome

Pooja Prakash Prabhu, Sudarshan Ballal, Rohan Augustine, Mitesh Shetty¹

Department of Nephrology, Manipal Hospitals, Bangalore, ¹Department of Medical Genetics, Manipal Hospitals, Bengaluru, Karnataka, India

Introduction

Hypoparathyroidism, Deafness. Renal dysplasia (HDR) syndrome (Barakat syndrome) is characterized the triad hypoparathyroidism, sensorineural deafness. and dvsplasia.[1,2] It was named HDR syndrome by Hasegawa et $al^{[3]}$ (OMIM# 146255). It is a rare autosomal dominant genetic disorder caused by haploinsufficiency of GATA-binding protein 3 (GATA3) gene on chromosome 10p14.[4] We describe a case of HDR syndrome, proven by genetic analysis, in a young adult who was previously suspected to have adynamic bone disease (ABD). He has a de novo and a novel mutation in the GATA3 gene, which has not been previously described in the literature.

Case Report

A 39-year-old male presented to us in February 2017 with incidentally detected hypertension and renal dysfunction (serum creatinine 2.7 mg/dl). There was no history of pedal edema, dysuria, oliguria, or hematuria. Also, there was no history of fever, joint pain, or rashes. No history of nonsteroidal

This is an open access journal, and articles are distributed under the terms of the Creative Commons Attribution-NonCommercial-ShareAlike 4.0 License, which allows others to remix, tweak, and build upon the work non-commercially, as long as appropriate credit is given and the new creations are licensed under the identical terms.

For reprints contact: WKHLRPMedknow_reprints@wolterskluwer.com

anti-inflammatory drug (NSAID) abuse, any alternate medication intake, or addictions was reported. He has bilateral hearing impairment since adolescence. On examination, his blood pressure was 150/90 mmHg. Systemic examination was normal except bilateral hearing loss. There was no family history of kidney disease.

Investigations done in the initial visit confirmed renal dysfunction (serum creatinine mg/dl) with normal electrolytes, hypocalcemia, and (serum calcium hyperphosphatemia 5.4 mg/dl, serum phosphorous 6.3 mg/dl, serum albumin 4.1 g/dl, serum alkaline phosphatase [ALP] 89 IU/ml). Urine albumin was 2+, and there were no active urinary sediments. Ultrasound abdomen and pelvis showed the presence of only left kidney measuring 9.9 cm in length, cortical thickness of 1.3 cm, with increased cortical echogenicity. Right kidney was not visible. Audiometry confirmed the presence of moderate degree of bilateral sensory neural hearing loss. A provisional diagnosis of chronic kidney disease (CKD)- Stage IV, left solitary functioning kidney, with CKD-mineral bone disease was made. He was started on tablet calcium carbonate 1.5 g/day, tablet calcitriol 0.25 µg/day, and

How to cite this article: Prabhu PP, Ballal S, Augustine R, Shetty M. A novel mutation in *GATA3* gene in a case of hypoparathyroidism, deafness, and renal dysplasia syndrome. Indian J Nephrol 2023;33:377-80.

Received: 13-06-2021 Accepted: 19-01-2022 Published: 21-02-2023

Address for correspondence:
Dr. Pooja Prakash Prabhu,
#101, Nandana, Dollars Scheme,
Nandini Layout, Bengaluru,
Karnataka - 560 096, India.
E-mail: pooja_sadvidya@yahoo.

Access this article online Website: https://journals.lww.com/ ijon/ DOI: 10.4103/ijn.ijn_250_21 Quick Response Code:

tablet sevelamer 400 mg thrice per day on out patients basis and was advised to review with serum parathyroid hormone (PTH) levels.

Four months later (July 2017), he was found to have an improvement in biochemistry (serum calcium 9.5 mg/dl, serum phosphorous 5 mg/dl, ALP 83 IU/ml), but a very low PTH (serum PTH 9.2 pg/ml [normal range 15-65 pg/ml]). He was suspected to have ABD; calcitriol and phosphate binders were stopped and he was started on injection teriparatide (rPTH 1-34) 20 µg subcutaneous once a day. He was compliant with his medications. His serum creatinine remained stable throughout, but there was persistent hypoparathyroidism. hypocalcemia and Computed tomography (CT) brain did not show any basal ganglia calcification. The bone scan was normal. His calcium requirement was almost 4 g/day, and he was continued on teriparatide injection 20 µg/day. The investigations done annually have been tabulated in Table 1.

In view of persistent hypocalcemia and hypoparathyroidism, in the background of CKD- Stage IV, left solitary functioning kidney, and bilateral hearing loss, a relook at our diagnosis of ABD was done. A possibility of HDR syndrome was considered. Patient underwent genetic counselling and was tested specifically for *GATA3* gene mutation. Next-generation sequencing was done, and he was found to have heterozygous frameshift variant, c681delC; P. Glu228SerfsTer38, in exon 3 of GATA3 gene. Sanger sequencing also confirmed the same [Figure 1]. It

was diagnosed as *pathogenic* as per the American College of Medical Genetics and Genomics (ACMG) guidelines. This is a novel mutation and has not been described earlier. Thus, our patient was diagnosed to have HDR syndrome/Barakat syndrome.

On retaking the family history, he was found to be the youngest among the four siblings, born out of a nonconsanguineous marriage. No history of hearing impairment among the family members was reported. He is married and has three children, with none of them have hearing impairment. None of the family members have undergone any formal testing for kidney ailments. Thus, our patient has a *de novo* mutation in the *GATA3* gene. In view of CKD- Stage IV, he has been advised to continue

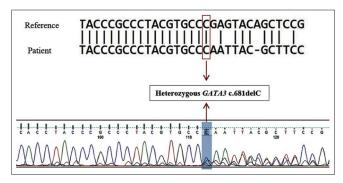

Figure 1: The blue highlighted area in the electropherogram shows a deletion of a nucleotide "C" in one allele (heterozygous deletion). Thus the electropherogram and NCBI nucleotide BLAST sequence shows disrupted from the position of the heterozygous nucleotide deletion

Table 1: List of annual investigations done for our patient										
	Feb 2017	July 2017	2018	2019	2021 13.9					
Hemoglobin (g/dl)	13.2	14.4	12.8	13.6						
Total counts (cells/dl)	8550	8270	6700	13700	7130					
Platelet counts (cells/dl)	3.3 lakhs	2.73 lakhs	2.8 lakhs	2.63 lakhs	3.19 lakhs					
Blood urea nitrogen (mg/dl)	50	27	24	25	23					
Serum creatinine (mg/dl)	2.7	3.2	3.2	3.08	3.2					
Serum calcium (mg/dl)	5.3	9.5	6.4	7.0	6.5					
Serum phosphorous (mg/dl)	6.2	5.0	6.0	4.8	4.8					
Serum albumin (g/dl)	4.1	4.0		4.0						
Serum alkaline phosphatase (IU/ml)	89	83	72	67	70					
PTH (pg/ml)		9.2	9.0	10.6	13.6					
Serum vitamin D (IU/ml)		52	44	43.5	39					
Serum TSH (m IU/I)	3.76			3.28						
Serum uric acid (mg/dl)	5.9			6.2						
Urine albumin (by dipstick)	2+			2+	2+					
Plan	Calcium, calcitriol, and sevelamer added	Impression: ? adynamic bone disease Calcium, calcitriol, and sevelamer stopped	Calcium and teriparatide added	Calcium, teriparatide continued CT brain was normal DEXA scan was normal	Patient had stopped teriparatide for 3 months Advised to restart					

CT=computed tomography, DEXA=dual-energy X-ray absorptiometry, PTH=parathyroid hormone, TSH=thyroid stimulating hormone

teriparatide injection and calcium supplements. His family members have been counselled about the need for further evaluation, blood tests, and genetic testing to diagnose the disease at the earliest.

Discussion

HDR syndrome/Barakat syndrome is characterized by the triad of hypoparathyroidism, sensorineural deafness, and renal dysplasia. This was first described in 1977 by Barakat *et al.* In two twin brothers with steroid-resistant nephrotic syndrome, bilateral sensory neural hearing loss, and hypoparathyroidism. It is a rare autosomal dominant genetic disorder caused by haploinsufficiency of *GATA3* gene on chromosome 10p14. GATA3 protein is one of the six members of the GATA family of transcription factors which are involved in the embryonic development of parathyroid glands, kidney, inner ear, thymus, and central nervous system (CNS).

A systematic review of 155 case reports of HDR syndrome published in various journals found hypoparathyroidism and deafness in 95% of patients and renal abnormality in only 60% of patients. [5] Deafness is the characteristic manifestation, which is bilateral, symmetrical sensorineural deafness. The degree of hearing loss and the age of onset may vary. Hypoparathyroidism has variable age of onset. Patients can have asymptomatic symptomatic hypocalcemia, with undetectable or low serum PTH levels. Renal anomalies can vary. Patients can have renal aplasia, dysplasia, hypoplasia, and vesicouretric reflux. Some case reports of diffuse proliferative glomerulonephritis and focal segmental glomerulosclerosis have also been described. [6]

Our patient had moderate bilateral sensorineural hearing loss, which started in his adolescence. He complained

of occasional fatigue and tiredness, but never had any classical complains of hypocalcaemia like muscle twitching or seizures. He was incidentally detected to have hypertension and CKD in the fourth decade of life. Based on these, HDR syndrome was suspected in our case. There are a few case reports of clinically diagnosed HDR syndrome diagnosed among Indian patients.^[7,8] In a case report published in Indian Journal of Nephrology by Singh et al.,^[9] the patient was clinically diagnosed to have HDR syndrome associated with hyperkalemia and renal tubular acidosis. Genetic analyses have not been done in these cases. To the best of our knowledge, our patient is the first case of HDR syndrome being diagnosed in India by genetic analysis.

There are 51 mutations of *GATA3* gene that have been described in literature. Our patient had a heterozygous frameshift variant, c. 681delc; pGlu228SerfsTer38, in exon 3 of *GATA3* gene. The variant is not reported in population database (gnomAD, 1000 genomes) and is a novel mutation. It is predicted to be damaging based on the in silico analysis (Genomic Evolutionary Rate Profiling [GERP] score and Mutation Taster). It has been classified as pathogenic as per the ACMG guidelines. This has also been submitted to the ClinVar database, but we are yet to receive ClinVar submission ID. A summary of phenotypic and genotypic characteristics of the present case and previously reported cases of HDR syndrome has been presented in Table 2.

ABD is more prevalent among dialysis patients, especially among diabetics and those who are on CAPD, but it is not uncommon to see it in CKD- stages 3–5, with a prevalence rate of about 18%.^[15] ABD is a state of relative hypoparathyroidism. Bone-specific ALP is the most useful marker of bone formation, and if elevated, it helps us to exclude ABD. There is no evidence about the diagnostic

Table 2: Summary of genotypic and phenotypic characteristics of patients reported in various case reports										
	Our case	Singh et al.[9]	Meena et al.[8]	Anne et al.[11]	Chen et al.[12]	Gul et al.[13]	Okawa et al.[14			
Gender	Male	Female	Male	Male	Male	Male	Female			
Age	39 years	39 years	20 years	13 years	19 years	13 years	33 years			
Clinical features	No symptoms	Seizures	Seizures	Tetany	Tetany	Tetany	Seizures			
Serum calcium levels (mg/dl)	5.4	3.9	3.4	6.4	7.4	6.7	5.2			
Serum phosphorous level (mg/dl)	6.3	10.5	7	8	5.3	9	4.86			
Intact PTH (pg/ml)	9.2	0.23	8.61	7.1	5	20	7			
Sensory neural deafness ^a	Moderate	Moderate	Severe	Moderate	Moderately severe	Moderately severe	Mild			
Renal anomaly	Solitary left kidney	Solitary right kidney	Solitary right kidney	Nil	Small kidneys	Small left pelvic kidney	Right renal dysplasia			
GATA3 gene mutation	Exon 3 C681delC; P Glu228 SerfsTer38	Not done	Not done	Whole gene deletion of <i>GATA3</i>	Exon 2 c. 529dupCp. Arg177profs X126	Exon 4 p.R276Q c. 827G>A	Exon 4 p.R299Q			

PTH=parathyroid hormone. ^aDegree of hearing loss: normal <25 dB, mild 26–40 dB, moderate 41-55 dB, moderately severe 56-70 dB, and profound >90 dB

value of any biochemical marker of bone remodelling (e.g., N-telopeptide, osteocalcin, etc.) as a predictor of bone histomorphometry among CKD or dialysis patients.

Our patient was initially suspected to have ABD as he had very low PTH levels. Bone histomorphometry evaluation was not done. Despite stopping calcitriol, phosphate binders, and initiating teriparatide injections, there was no improvement in the calcium and PTH levels. In the background of CKD-solitary functioning left kidney, early-onset sensorineural hearing loss, and persistently low PTH levels despite all therapies, we reconsidered our diagnosis of ABD. Genetic analysis has helped us in confirming our clinical diagnosis of HDR syndrome.

Our patient has been advised to continue calcium supplements and teriparatide injections in view of CKD- Stage IV- solitary functioning kidney. Calcitriol has not been started as it may lead to hypercalciuria and nephrocalcinosis. All his siblings and children have been advised to undergo evaluation to diagnose this disease at the earliest.

Conclusion

As far as we know, this is the first case report of HDR syndrome in India proven by genetic analysis. Our patient has a novel and a *de novo* mutation in the *GATA3* gene. There should be a high index of clinical suspicion of a genetic ailment, especially if the patient has both kidney and ear involvement. Genetic analysis will help us in diagnosing the disease entity at the earliest and enable us to counsel the patient regarding the prognosis of the disease in the long term.

Declaration of patient consent

The authors certify that they have obtained all appropriate patient consent forms. In the form the patient(s) has/have given his/her/their consent for his/her/their images and other clinical information to be reported in the journal. The patients understand that their names and initials will not be published and due efforts will be made to conceal their identity, but anonymity cannot be guaranteed.

Financial support and sponsorship

Nil.

Conflicts of interest

There are no conflicts of interest.

References

- Barakat AY, D'Albora JB, Martin MM, Jose PA. Familial nephrosis, nerve deafness, and hypoparathyroidism. J Pediatr 1977;91:61-4.
- Bilous RW, Murthy G, Parkinson DB, Thakker RV, Coulthard MG, Burn J, et al. Brief report: Autosomal dominant familial hypoparathyroidism, sensorineural deafness and renal dysplasia. N Eng J Med 1992;327:1069-74.
- Hasegawa T, Hasegawa Y, Aso T, Koto S, Nagai T, Tsuchiya Y. HDR syndrome (hypoparathyroidism, sensorineural deafness, renal dysplasia) associated with del (10)(p13). Am J Med Genet 1997;73:416-8.
- Van Ecsh H, Groenen P, Nesbit MA, Schuffenhauer S, Lichtner P, Vanderlinden G, et al. GATA3 haploinsufficiency causes human HDR syndrome. Nature 2000;406:419-22.
- Belge H, Dahan K, Cambier JF, Benoit V, Morelle J, Bloch J. Clinical and mutational spectrum of hypoparathyroidism, deafness and renal dysplasia syndrome. Nephrol Dial Transplant 2017;32:830-7.
- Chenourad A, Isidor B, Allain-Launay E, Moreau A, Le Bideau M, Roussey G. Renal phenotypic variability in HDR syndrome: Glomerular nephropathy as a novel finding. Eur J Pediatr 2013;172:107-10.
- Gurram C, Narayana P, Kalbande S. Hypoparathyroidism, deafness and renal failure: A case of Barakat syndrome. Eur J Mol Clin Med 2020;7:5723-25.
- Meena RL, Maloo SK, Samar N, Ruhela A, Saini S. J Assoc Physicians India 2015;63:73-5.
- Singh K, Sethi J, Bhargava V. Hyperkalemia unveiled: A case of Barakat syndrome. Indian J Nephrol 2020;30:135-6.
- Cheon CK, Kim GH, Yoo HW. The first Korean case of HDR syndrome confirmed by clinical and molecular investigation. Yonsei Med J 2015;56:300-3.
- Anne D, Joseph D, Sirisena ND, Kumanan T, Sujanitha V, Strelow V, et al. Hypoparathyroidism Sensorineural deafness and renal disease (Barakat syndrome) caused by a reduced gene dosage in GATA3: A case report and review of literature. BMC Endocr Disord 2019;19:111.
- Chen L, Chen B, Leng W, Lui X, Wu Q, Ouyang X, et al. Identification of a novel de novo GATA3 mutation in a patient with HDR syndrome. J Int Med Res 2015;43:718-24.
- Gul YM, Heves K, Akie N, Maki F, Sukru H. Novel de novo GATA binding protein 3 mutation in a Turkish boy with Hypoparathyroidism, deafness and renal dysplasia syndrome. J Clin Res Pediatric Endocrinol 2015;7:344-8.
- 14. Okawa T, Yoshida M, Usui T, Kodou T, Iwasaki Y, Fukuoka K. A novel loos of function mutation in GATA3 (p.R299Q) in a Japanese family with Hypoparathyroidism, deafness and renal dysplasia syndrome. BMC Endocr Disord 2015;15:66-8.
- Kidney Disease: Improving Global Outcomes (KDIGO) CKD-MBD Work Group. KDIGO clinical practice guideline for diagnosis, evaluation, prevention, and treatment of chronic kidney disease- mineral bone disorder (CKD-MBD). Kidney Int Suppl 2009;113:S1-130.