Collagenofibrotic Glomerulopathy

Sir,

Collagenofibrotic glomerulopathy was first described by Arakawa in 1979.^[1] Till now, 13 patients were reported from India in three publications. We present a patient of collagenofibrotic glomerulopathy from our institute. We also present an overview of all patients reported from India [Table 1].

A 54-year-old female had been a nondiabetic and hypertensive for the past 1 year. About 2 years ago, she had swelling of feet, facial puffiness, and abdominal distension over a period of 1 month. She was evaluated at another nephrology facility. The investigations performed then were urine albumin: 3+, urine protein-creatinine ratio: 9.5, and serum albumin: 1.9 g/dl. She then underwent a renal biopsy. There were 13 glomeruli, all were enlarged in size. There were a few pale eosinophilic acellular, weakly periodic acid–Schiff (PAS) positive material in mesangium. Similar material was found along the capillary loops. There were negative with silver stain. The Congo red stain does not show apple green birefringence. The negative Congo red confirmed even on thick section. There was no

Indian Journal of Nephrology | Volume 27 | Issue 4 | July-August 2017

hypercellularity, necrotizing lesions, or crescents. Tubules and interstitium showed atrophy, fibrosis, or interstitial deposits. There was hyalinosis of small arterioles, tunica media hyperplasia, and no vasculitis. Immunofluorescence microscopy showed focal and segmental trapping of IgM, 1+, and C3 and trace positive in the areas of hyalinosis. C1q, IgA, IgG, C3, and fibrin were negative. It was reported as membranoproliferative glomerulonephritis. Prednisolone and angiotensin-converting enzyme inhibitors (ACEi) were given as the treatment.

She presented to our institute with the history of worsening anasarca. The blood pressure was 150/100 mmHg. The investigations were serum creatinine: 2.3 mg/dl, blood urea: 54 mg/dl, hemoglobin: 6.3 g/dl, total serum proteins: 4.8 g/dl, serum albumin: 2.0 g/dl, and 24 h urine protein: 9.3 g. The peripheral smear revealed normocytic normochromic anemia with occasional macrocytes. She showed negative serologies for antinuclear antibody, hepatitis C, hepatitis B, and human immunodeficiency virus and had normal serum C3 and C4 levels. Antineutrophil cytoplasmic antibody serologies were negative. There was no previous family

Figure 1: Electron microscopy shows curvilinear bands of collagen in the mesangium history of renal disease or signs/symptoms of nail-patella syndrome. A second renal biopsy was performed. The findings were there were ten glomeruli. One glomerulus was globally sclerotic. The remaining were enlarged with deposition of a pale PAS and silver negative material in the mesangium in a diffuse and nodular pattern [Supplementary Figures 1 and 2]. This material is also focally deposited over the capillary loops. It was blue on trichrome stain [Supplementary Figure 3]. The Congo red stain for amyloid was negative. The capillary loops showed double contours. There was no endocapillary proliferation, necrotizing lesions, or crescent formation. The interstitial fibrosis and tubular atrophy involved 25% of the core. Prominent arteriolar hyalinosis was present. The electron microscopy displayed the expansion of the mesangium by curvilinear bands of collagen [Figure 1]. The glomerular basement 332

Letters to Editor

Serial	Reference	Age/sex	Serum	24 h urine	Hemoglobin (g/dl)	Hematuria	Hypertension	Previous	Outcome
number			creatinine	e protein (g)				history	
			(mg/dl)						
1	[2]	40/female	0.84	5.83	13.31	Present	Yes	-	3 years after diagnosis, partial remission of proteinuria was noted (decreased from 5.83 to 2.8 g/day)
2	[2]	20/male	2.0	3.4	8.0	Absent	Yes	-	He was stable clinically and biochemically till past 1 year
3	[3]	31/male	1.0	3.0	-	Absent	Yes	-	-
4	[3]	29/male	1.7	7.1	-	Present	Yes	-	-
5	[3]	39/male	3.2	3.5	-	Absent	Yes	-	-
6	[3]	36/male	1.7	4.5	-	Present	Yes	-	-
7	[3]	32/male	1.0	8.3	-	Present	No	-	-
8	[3]	38/male	2.2	3.9	-	Present	Yes	-	-
9	[3]	27/male	-	6.1	-	Absent	Yes	-	-
10	[3]	34/female	0.5	5.9	-	Absent	Yes	-	-
11	[4]	53/male	Normal	5.0			Yes	Psoriasis	-
12	[4]	32/male	-	3.6	-	-	No	-	-
13	[4]	40/male	-	2.0	-	-	No	-	-

Table 1: Patients of collagenofibrotic glomerulonathy reported from India

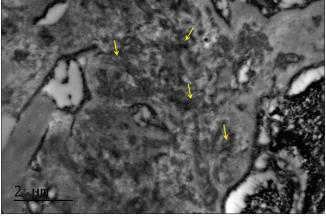

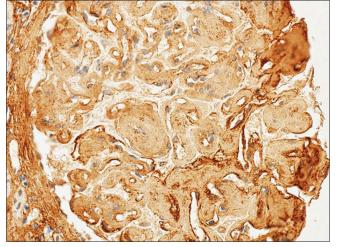

Figure 2: Immunohistochemical stain for Type III collagen is positive over the glomeruli capillary loops and mesangium

membrane was globally thickened. Visceral epithelial cells show severe foot process effacement. No immune type electron dense deposit was visible. The immunoperoxidase stain for collagen III was positive [Figure 2]. She was started on prednisolone 1 mg/kg/day, ACEi, and angiotensin receptor blockers. During next 2 months, the serial serum creatinine values showed a declining trend, $2.2 \rightarrow 1.9 \rightarrow 1.5 \rightarrow 0.9$ mg/dl.

Financial support and sponsorship

Nil.

Conflicts of interest

There are no conflicts of interest.

M. H. K. Reddy, A. C. V. Kumar, V. S. Chandra, N. Praveen, A. A. Kurien¹, B. Sangeetha, R. Ram

Department of Nephrology, Sri Venkateswara Institute of Medical Sciences, Tirupati, Andhra Pradesh, 'Department of Pathology, Renopath, Chennai, Tamil Nadu, India

Address for correspondence:

Dr. R. Ram, Department of Nephrology, Sri Venkateswara Institute of Medical Sciences, Tirupati, Andhra Pradesh, India. E-mail: ram_5_1999@yahoo.com

References

- Arakawa M. Idiopathic mesangio-degenerative glomerulopathy. Jpn J Nephrol 1979;21:914-5.
- Patro KC, Jha R, Sahay M, Swarnalatha G. Collagenofibrotic glomerulopathy - Case report with review of literature. Indian J Nephrol 2011;21:52-5.
- Kurien AA, Larsen CP, Cossey LN. Collagenofibrotic glomerulopathy. Clin Kidney J 2015;8:543-7.
- 4. Duggal R, Nada R, Rayat CS, Rane SU, Sakhuja V, Joshi K.

Collagenofibrotic glomerulopathy-a review. Clin Kidney J 2012;5:7-12.

This is an open access article distributed under the terms of the Creative Commons Attribution-NonCommercial-ShareAlike 3.0 License, which allows others to remix, tweak, and build upon the work non-commercially, as long as the author is credited and the new creations are licensed under the identical terms.

Access this article online					
Quick Response Code:	Website: www.indianjnephrol.org				
	DOI: 10.4103/ijn.IJN_227_16				

How to cite this article: Reddy MH, Kumar AC, Chandra VS, Praveen N, Kurien AA, Sangeetha B, *et al.* Collagenofibrotic glomerulopathy. Indian J Nephrol 2017;27:331-3.

© 2017 Indian Journal of Nephrology | Published by Wolters Kluwer - Medknow

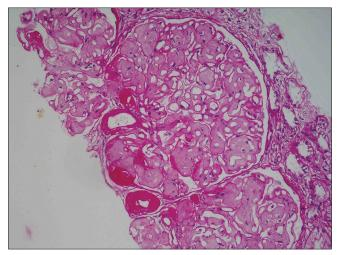

Supplementary Figure 1: There is mesangial expansion by periodic acid–Schiff negative material (×400)

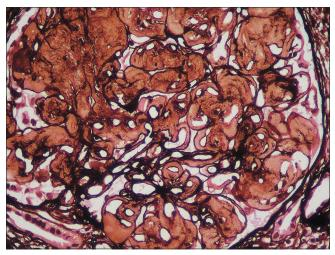

Supplementary Figure 2: Jones methenamine silver stain shows double contour formation over the peripheral capillary loops (×400)

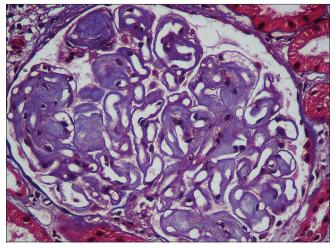

Supplementary Figure 3: The mesangial deposits stain blue on Masson's trichrome (x400) $% \left(\left(x^{2}\right) \right) =\left(x^{2}\right) \left(x^{2}\right) \left$