# Herpes Simplex Virus Type-2 Nephritis: An Unexpected Plot Twist in a Kidney Transplant Recipient

### **Abstract**

Infections remain an important cause of morbidity in kidney transplant recipients, particularly in the early post-transplant period. This window coincides with an increased risk of acute rejections. Prompt identification of the cause of graft dysfunction is paramount to ensure good outcomes. This case report presents a 32-year-old male undergoing his second living-related kidney transplantation, complicated by herpes simplex virus-2 (HSV-2) nephritis. Despite favorable initial graft function, he developed odynophagia post-operatively, leading to the diagnosis of HSV-related esophageal ulcers. Subsequent acute graft dysfunction prompted biopsy, revealing HSV-2-related acute tubular injury. Prompt initiation of intravenous acyclovir resulted in graft recovery. This case underscores the importance of considering uncommon viral etiologies in post-transplant complications and highlights the role of timely diagnosis and treatment in preserving graft function.

**Keywords:** Herpes simplex virus-2 Nephritis, HSV nephritis, Post-transplant viral infections, Graft dysfunction, Kidney transplantation, Acute rejection

## Introduction

Infections frequently complicate the course of solid organ transplant recipients. Herpes simplex virus (HSV) infection can be acquired from the environment, and the disease may result from the reactivation of latent infection or transmission from the donor. Although graft dysfunction caused by the direct impact of HSV, such as interstitial nephritis, is recognized, only a few cases have histopathologically confirmed the presence of HSV. In this report, we present the clinical course of a kidney transplant recipient who developed HSV-related nephritis and subsequently achieved complete recovery following antiviral therapy.

## **Case Report**

A 32-year-old gentleman was admitted for a second living-related kidney transplantation from his mother. He underwent fulguration of posterior urethral valves at the age of 10 years but gradually progressed to end-stage kidney disease over the next decade. He had undergone his first kidney transplantation in 2010 with his father as the donor. However, his creatinine levels increased to 1.5 mg/dL the following year, prompting a graft biopsy, which revealed features of chronic allograft nephropathy. The graft failed over the next decade, necessitating the evaluation for a pre-emptive kidney transplantation.

He had a 8/12 HLA-allelic match and had low panel reactive antibody (Class 1%–4% and Class 2%–7%). Both the donor and the recipient were seropositive for cytomegalovirus (CMV) antibodies. He received 5 mg/kg antithymocyte globulin for induction and was initiated on triple-drug immunosuppressive therapy with tacrolimus, mycophenolate sodium, and prednisolone. The patient achieved good graft function, with a decline in serum creatinine to 0.7 mg/dL by postoperative day 3.

However, on postoperative day 6, the patient developed odynophagia, prompting an upper GI endoscopy, which revealed esophageal ulcers, and the histopathology findings were suggestive of HSV-related ulcers [Figure 1]. Valganciclovir dosage was increased to 900 mg/day. His symptoms abated, and he was discharged after 2 days, with a serum creatinine level of 0.9 mg/dL.

During a routine outpatient visit on postoperative day 14, the patient's serum creatinine had risen to 2.1 mg/dL and tacrolimus level was 3.92 ng/mL. Systemic examinations, including genitals, were unremarkable. Suspecting acute rejection, a kidney biopsy was performed and the patient was pulsed with 250 mg methylprednisolone per day for 3 days. Biopsy revealed diffuse acute tubular injury with cytopathic changes in tubular cells [Figure 2]. Immunohistochemistry showed staining for HSV-2 in some tubular nuclei, consistent with HSV nephritis. Intravenous acyclovir was initiated at a dose of 10 mg/kg thrice daily. Subsequently, the graft function improved, and the serum creatinine decreased to 0.9 mg/dL over the next 2 days. Acyclovir was continued for a total of 2 weeks. This was followed by valganciclovir prophylaxis for the next 3 months.

## **Discussion**

Approximately 70% kidney transplant recipients experience at least one episode of infection within 3 years. The risk of infection primarily depends on the exposure

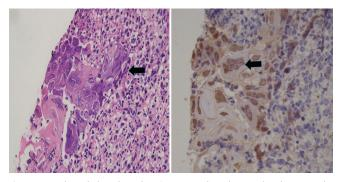

Figure 1: Esophageal ulcer shows keratinocytes with viral cytopathic changes in the form of nuclear enlargement with ground glass appearance (black arrow) (original magnification  $\times 400$ ; Hematoxylin and Eosin). HSV2 immunohistochemistry shows nuclear positivity in the affected keratinocytes (black arrow) (original magnification  $\times 400$ ; HSV2 immunohistochemistry).

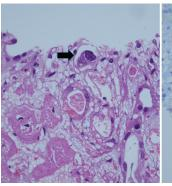

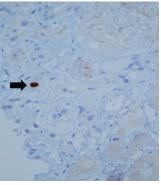

**Figure 2:** Renal biopsy shows patchy cortical infarction with occasional large endothelial cells (black arrow) with ground glass nuclei (original magnification ×400; Hematoxylin and Eosin). HSV2 immunohistochemistry shows nuclear positivity (black arrow) in the enlarged endothelial cell (original magnification ×400; HSV2 immunohistochemistry).

to potential microorganisms and the host's susceptibility, which is influenced by net immunosuppression status.

In India, the seroprevalence of HSV-2 in the adult population is 10.1%.¹ Post-transplant HSV infections are, however, uncommon, probably because the anti-cytomegaloviral prophylaxis with valganciclovir is also protective against HSV.

HSV infection is typically acquired through abraded skin or mucosal surfaces. After primary infection, the virus can remain dormant in ganglionic neurons and may be reactivated in states of immunosuppression. Although instances of primary HSV infection transmission through transplantation are rare, they are well documented.<sup>2-4</sup> Routine screening of potential donors and recipients for HSV serology is not performed at our center. However, the absence of any clinically apparent HSV illness in the donor makes this possibility less likely.

Only two reported cases of biopsy-proven HSV-related interstitial nephritis have been described in the literature. The first reported case was of a 35-year-old lady who developed HSV nephritis following a cadaveric kidney transplant. Graft function remained poor, leading to graft nephrectomy approximately 3 weeks post transplant. The second case-report described a patient who developed acute graft dysfunction eventually attributed to HSV-related acute hemorrhagic nephritis.

In our patient, graft dysfunction was preceded by HSV-related esophageal ulcers. Although acute rejection was suspected clinically, graft biopsy played a crucial role in confirming the diagnosis. Timely recognition is essential as appropriate treatment leads to favorable graft recovery.

### **Declaration of patient consent**

The authors certify that they have obtained all appropriate patient consent.

#### **Conflicts of interest**

There are no conflicts of interest.

## Lovy Gaur<sup>1</sup>, Rajan Duggal<sup>2</sup>, Manoj Kumar Singhal<sup>1</sup>

<sup>1</sup>Department of Nephrology and Kidney Transplantation, Max Superspeciality Hospital, Vaishali, Ghaziabad, UP, <sup>2</sup>Department of Histopathology and Cytopathology, BLK Max Superspeciality Hospital, New Delhi, India

## Corresponding author:

Dr. Lovy Gaur, Department of Nephrology and Kidney Transplant, Max Superspeciality Hospital, Sector- 1, Vaishali, Ghaziabad - 201 002, UP, India. E-mail: drlovygaur@qmail.com

### References

- Sgaier SK, Mony P, Jayakumar S, McLaughlin C, Arora P, Kumar R, et al. Prevalence and correlates of Herpes Simplex Virus-2 and syphilis infections in the general population in India. Sex Transpl Infect 2011;87:94-100.
- Koneru B, Tzakis AG, DePuydt LE, Demetris AJ, Armstrong JA, Dummer JS, et al. Transmission of fatal herpes simplex infection through renal transplantation. Transplantation 1988;45:653-6.
- Dummer JS, Armstrong J, Somers J, Kusne S, Carpenter BJ, Rosenthal JT, et al. Transmission of infection with herpes simplex virus by renal transplantation. J Infect Dis 1987;155:202-6.
- Macesic N, Abbott IJ, Kaye M, Druce J, Glanville AR, Gow PJ, et al. Herpes simplex virus-2 transmission following solid organ transplantation: Donor-derived infection and transplantation from prior organ recipients. Transpl Infect Dis 2017;19:e12739.
- Silbert PL, Matz LR, Christiansen K, Saker BM, Richardson M. Herpes simplex virus interstitial nephritis in a renal allograft. Clin Nephrol 1990;33:264-8.
- Hemmersbach-Miller M, Duronville J, Sethi S, Miller SE, Howell DN, Henshaw N, et al. Hemorrhagic herpes simplex virus type 1 nephritis: An unusual cause of acute allograft dysfunction. Am J Transpl 2017;17:287-91.

This is an open access journal, and articles are distributed under the terms of the Creative Commons Attribution-NonCommercial-ShareAlike 4.0 License, which allows others to remix, tweak, and build upon the work non-commercially, as long as appropriate credit is given and the new creations are licensed under the identical

**How to cite this article:** Gaur L, Duggal R, Singhal MK. Herpes Simplex Virus Type-2 Nephritis: An Unexpected Plot Twist in a Kidney Transplant Recipient. Indian J Nephrol. 2024;34:512-3. doi: 10.4103/ijn.ijn\_359\_23

Received: 14-08-2023; Accepted: 30-08-2023; Online First: 06-11-2023; Published: 30-08-2024

**DOI:** 10.4103/ijn.ijn\_359\_23

